A Non-Response Study 24-months Following Hip Arthroscopy.

Degree project in Medicine Harald Olsson



GÖTEBORGS UNIVERSITET

Gothenburg, Sweden 2019-11-09

Supervisor: Mikael Sansone, MD PhD
Department of Orthopaedics
Institute of Clinical Sciences
The Sahlgrenska Academy
University of Gothenburg

List of abbreviations

Antero-posterior: AP Body mass index: BMI

CAM-pincer-morphology: CPD Computer tomography: CT

Copenhagen Hip and Groin Outcome Score: HAGOS

Delayed gadolinium enhanced magnetic resonance imaging of cartilage: dGEMRIC

External snapping hip syndrome: ESHS

Femoroacetabular impingement-syndrome: FAIS Flexion-abduction-external rotation: FABER Flexion-adduction-internal rotation: FADIR

Hip Sports Activity Scale: HSAS

Iliotibial: IT

Internal snapping hip syndrome: ISHS

International Hip Outcome Tool 12: iHOT-12

Lateral center edge angle: LCEA

Magnetic resonance arthrography: MRA Patients reported outcome measures: PROMs

Snapping hip syndrome: SHS Total hip arthroplasty: THA Visual analogue scale: VAS

Quality of Life: QoL

Table of Contents

1. Abstract	
2. Populärvetenskaplig sammanfattning - En bortfallsstudie 24 månader följande höftartroskopi	
3. Introduction	
3.1 Loss to follow-up.	
3.2 Main pathologies corrected through Hip Arthroscopy	
3.2.1 Femoroacetabular-impingement	
3.2.1.1 Aetiology	
3.2.1.2 Epidemiology	
3.2.1.3 Symptoms & clinical findings	
3.2.1.4 Treatment	
3.2.1.5 Outcome	1′
3.2.2 Labrum injury	19
3.2.2.1 Aetiology	19
3.2.2.2 Epidemiology	19
3.2.2.3 Symptoms & clinical findings	19
3.2.2.4 Treatment	22
3.2.2.5 Outcome	22
3.2.3 Cartilage lesions	23
3.2.3.1 Aetiology	23
3.2.3.2 Epidemiology	23
3.2.3.4 Symptoms & clinical findings	
3.2.3.5 Treatment	
3.2.3.6 Outcome	
3.2.4 Snapping hip syndrome	2
3.2.4.1 Aetiology	
3.2.4.2 Epidemiology	28
3.2.4.3 Symptoms & clinical findings	
3.2.4.4 Treatment	
3.2.4.5 Outcome	30
4. Method	31
4.1 Overview.	3
4.2 Collecting data	31
4.3 Statistical analysis	
5. Results	34
5.1 Follow-up.	34
5.2 Baseline Characteristics	35
6. Discussion	38
7. Limitations	40
8. Conclusion	4
9. Acknowledgements	42
10. Rescources	42
11. Appendices	4′
11.1 Patient Reported Outcome Measures	4′
11.1.1 Hip Sports Activity Scale	4´
11.1.2 Satisfied with operation	48
11.1.3 The international Hip Outcome Tool 12	
11.1.4 Copenhagen Hip and Groin Outcome Scale	
11.1.5 Hip-VAS	
11.1.6 EQ5D-5L	
11.2 Sample Correspondence	
11.3 Surgeon reported data	59

1. Abstract

Title: A Non-Response Study 24-months following Hip Arthroscopy.

Author, year: Harald Olsson, 2019.

Supervisor: Mikael Sansone.

Institution: Department of Orthopaedics, Institute of Clinical Sciences, The Sahlgrenska Academy, University of Gothenburg.

Background: Clinics in Gothenburg, Sweden, have since 2011 documented the patient reported outcome measures (PROMs) in a local Hip Arthroscopy Registry in order to evaluate different subgroups, improve diagnostics and further refine treatments. PROMs are collected pre-operatively and with a follow-up time of 1, 2 respectively 5 years post-surgery. One of the main concerns of registry studies is the loss to follow-up as the proper evaluation of data obtained from a registry require a high response rate. The accepted percentage of Non- response could be anywhere from 20% to 60%, which is dependent on the level of Non-response bias.

Aim: The primary aim of this study is to compare potential outcome differences between the Responders and the Late-responders. The secondary aim is to compare baseline characteristics.

Methods: Prospective observational study of registry data. All 503 (397 Responders and 107 Non-responders) participants underwent Hip Arthroscopy in 2015 and/or 2016 due to Hip pain. Non-responders were contacted during July 2019 and encouraged to participate in this study, which includes comparisons of Baseline characteristics and Clinical outcomes at Follow-up.

Results: There were no differences in The Copenhagen Hip and Groin Outcome Score, The International Hip Outcome Tool-12, European Quality of life-5 domains-5 levels, Hip function-Visual analogue scale. However, Late-responders were 16.5% (95% CI: -26.6, -6,4) less satisfied with their operation. This study found four significant differences in baseline characteristics: 1) The Late-responders were 4.10 years younger (95% confidence interval (CI): 1.51, 7.12) 2) Konan type 1b cartilage lesion: Responders 1.7% (95% CI: 0.8, 3.1) versus Late-responders 5.1% (95% CI: 2.2, 9.7) 3) Hip sports activity scale-before symptom onset: Responders 5.40 (95% CI: 5.21, 5.49) versus Late-responders 5.92 (95% CI: 5.53, 6.32) 4) Hip sports activity scale-during adolescence: Responders 5.80 (95% CI: 5.61, 5.99) versus Late-responders 6.42 (6.08, 6.76). There were no significant differences in body mass index, sex, pathologies, symptom duration, Hip sports activity scale-at surgery or other chondral lesions.

Conclusion: The Late-responders have comparable outcomes to that of the Responders. Some baseline characteristics suggest that the Late-responders might differ from the Responders.

Keywords: Non-response, Follow-up, Bias, Hip arthroscopy, Patient reported outcome measures, Registry

2. Populärvetenskaplig sammanfattning - En bortfallsstudie 24 månader följande höftartroskopi.

Ortopedin i Sverige har länge varit i framkant på många områden. En av många framgångsfaktorer är ett tidigt nyttjande av kvalitetsregister, vilka tillåter att kliniker kan jämföra sina behandlingar och rutiner med andra kliniker. Detta gör att styrkor och svagheter i behandlingar lyfts fram och på sikt förändrar hur vården förebygger, utreder och behandlar sjukliga tillstånd. Ett sådant register är det lokala Höftskopiregistret i Göteborg. Detta register omfattar data på patienter som genomgår titthålskirurgi i och kring höftleden, samt följer upp dessa med enkäter för att utvärdera behandlingseffekt.

Kvalitetsregister är ett mycket användbart redskap, men riskerar dessvärre bli föremål för snedvridning som registret inte representerar hela patientpopulationen. Detta är en konsekvens av många patienter antigen väljer att helt avstå från att delta i registret eller på grund av att de faller bort från uppföljningen. Det senare kan ske till följd av exempelvis tekniska skäl, såsom att patienten byter kontaktuppgifter, eller för att behandlingen har gett ett resultat som gjort att patienten saknar intresse i att fortsätta delta i uppföljningen.

Denna studie följde upp patienter som hade opererats på Ortho Center, Göteborg, under åren 2015 och 2016 samt hade fallit ur 24-månadersuppföljningen för att jämföra dessa (Bortfallet) med de patienter som svarade på den tänkta uppföljningen. Bortfallet kontaktades via telefon, där de tillfrågades om de ville delta i jämförelsen. Om patienterna tackade ja fick de ett e-post med en länk till enkätundersökningen. Av de 152 personer som inte hade svarat på uppföljningen så ingick 107 personer i vår studie. De främsta anledningarna till att resterande 45 patienter inte kunde delta var på grund av att de antingen saknade intresse att delta eller hade genomgått en operation som gjorde de var olämpliga att delta, exempel på sådan operation var om de hade fått en höftprotes.

Studien kombinerar subjektiva utfallsmått via enkätsvar och mer objektiva parametrar, såsom diagnos och broskskada vid operationstillfället. Uppföljningen utgörs endast av patientrelaterade data.

Studien visar att bortfallsgruppen är jämförelsebar med svarsgruppen. Studien återfann dock vissa betydande skillnader i sekundära utfall, där bortfallsgruppen var 1) något yngre 2) i högre utsträckning involverade i idrott när de var unga och innan symtomdebut 3) mer sannolika att ha en mindre broskskada i höften 4) mindre nöjda med sin operation. Dock rapporterar de två grupperna samma höftfunktion. Detta kluster kan potentiellt tolkas som att yngre idrottande individer faller ur uppföljningen på grund av att de

inte återfår samma höga aktivitetsnivå som de hade innan de fick symtom av sin sjukdom. Andra studier har dock visat att yngre individer är generellt mer missnöjda med sin sjukhusvård än vad äldre individer är, vilket gör skillnaden i nöjdhet något svårtolkad. Alltså går det i dagsläget inte att utesluta att ovan aktiva grupp har en högre tendens att falla ur uppföljningen, medan studien slår fast att svarsgruppen har lika stor nytta av operationen som bortfallsgruppen.

3. Introduction

Hip arthroscopy is a relatively young discipline, first introduced during the 1980's [1]. Arthroscopy of the hip were at first limited to a few indications, such as debridement of the hip, the usage has broadened as knowledge, surgical techniques and technological tools have advanced [1]. Hip arthroscopy of today most often include surgical correction of femoroacetabular impingement syndrome (FAIS), exostosis, external/internal snapping hip and cartilage damage [2]. Clinics in Gothenburg, Sweden, have since 2011 documented the patient reported outcome measures in a local Hip Arthroscopy Registry in order to evaluate different subgroups, improve diagnostics and further refine treatments [3]. PROMs are collected pre-operatively and with a follow-up time of 1, 2 respectively 5 years post-surgery. All included subjects have been given preceding verbal and written information about the follow-up and agreed to participate.

3.1 Loss to follow-up

One of the main concerns of registry studies is the loss to follow-up as the proper evaluation of data obtained from a registry require a high response rate. If the outcome is associated with the loss to follow-up then the study will require a higher response rate compared to if such bias is non-existent. The data is considered adequate with a minimum of 40% participation and no Non-response bias [4]. If Non-response bias is present, then there are risks of serious underestimations at 80% participation [4]. A Finnish study monitored loss to follow-up during a 25-year period recognized that younger women were more inclined to respond to follow-up than their male counterparts [5]. This becomes problematic as male subjects are more prone to both advanced intraarticular lesions and combined cam-pincer morphology [6], thus possibly benefiting more from arthroscopic intervention than the female group. Another potential mechanism and somewhat well-established truth is that subjects with worse outcome are more prone to be lost to follow-up than those with better outcome. When considering the above studies, then we cannot exclude the possibility that the local Hip registry might be subject to Non-response bias.

Stålman et al. recently analysed the non-response group 2-years following anterior cruciate ligament surgery [7]. This study confirmed that the non-response group are more inclined to

consist of younger subjects and/or men. The study was however not able to identify any differences in outcome when comparing the non-responders to the responders.

It is very plausible that the clientele of hip arthroscopy is very similar to that of knee arthroscopy, thus not generating any differences between the two groups. However, this issue cannot be left investigated, hence our efforts to illuminate if such may be the case.

3.2 Main pathologies corrected through Hip Arthroscopy

3.2.1 Femoroacetabular-impingement

3.2.1.1 Aetiology

The underlying development om FAIS is poorly understood. This issue has been addressed in a multidisciplinary setting and pointed out as a research area of special interest [8].

CAM-pincer-morphology (CPM) with hip pain (i.e. FAIS) has been more frequently reported in populations that are more physically active. CPM has been shown to be a more prominent feature in populations dedicated to domestic/recreational physical activities, compared to those engaged in competitive sports [9]. This finding aligns with the theory composed by Agricola et al. [10] which suggest that CAM-deformities could be the result of structural adaptation in the adolescent due to high impact forces. When surgery-based correction is implemented there is no recurrence of the CAM-deformity [11], which further supports the idea proposed by Agricola et al. The cam deformity seems to be a product of pathological development during closure of the proximal femurs' physis [12]. Laor et al. suggest that physeal widening in the knee amongst child athletes could be due to stress injury [46]. It is tempting to think that the femur neck function in the same manner.

Pincer morphology is due to a deep acetabular socket, which provides an over-coverage of the femoral head and a restricted range of motion in the hip. In the terminal portion of the motion, contact occurs between the femoral neck and acetabular rim. There is a transmission of force via the labrum to the acetabular cartilage, causing ossification at the base of labrum. The ossification is usually quite narrow and located circumferentially the postero-inferior ossification of the labral base is thought to be caused by a posterior subluxation during hip flexion, as contact between the posteriormedial head of femur and posteroinferior. Coxa

profunda is the most common hip morphology associated to pincher, other associated morphologies are protrusio, retroversion and ossification of the labrum [13].

3.2.1.2 Epidemiology

A systematic review by Mascarenhas et al. [29] included studies of asymptomatic, symptomatic and athletic populations evaluating imaging prevalence of findings positive for FAIS-morphology. The findings suggest that FAIS-morphology is overrepresented amongst athletes. The differences between the three groups were the least when comparing the Symptomatic group to the Athletic group, as the only significant difference was regarding the alpha angle. The included radiologic signs in the study were the alpha angle, cross-over sign, CAM-, pincer-respectively CAM-pincer-morphology. These findings will be described in dept in a later segment.

A combined systematic review and meta-analysis by Nepple et al. investigating the association of sports participation and proximal cam-deformity show that the main practitioners at risk are hockey and basketball [30]. The included studies seem to indicate that hockey practitioners are at 10 times the risk, whereas basketball practitioners are at 4 times the risk to develop cam-deformity. All sports involving jumping motions seemed to be associated to cam-deformity [30].

3.2.1.3 Symptoms & clinical findings

The most characteristic symptom of FAI is pain [14], most typically located to the hip or groin, other occurring sites include thigh, buttock, knee and lower back, typically associated with motion or position. Some patients describe mechanical symptoms such as stiffness, locking or giving away [15].

Clinical testing includes flexion-adduction-internal rotation impingement test (FADIR-impingement test) which is performed in supine position. The test is considered positive if the patient experiences familiar pain and/or loss in range of motion. FADIR tests for the most common cam-morphology, located in the anterosuperior portion of the femoral neck to head-neck-junction. A cross-sectional study of young ice hockey players evaluating FADIR as a screening method had during a sensitivity of 41% and a specificity of 47% for cam and/or pincer morphology [16]. Other studies on the FADIR-test show similar results, but with very wide

confidence intervals, which implies that the FADIR-test lacks in specificity [17]. Reiman et al evaluated the FADIR-impingement test using a meta-analysis on candidates for hip arthroscopy, the results suggest that FADIR has a sensitivity and specificity of 0.94-0.99 respectively 0.05-0.09 [18], which makes the FADIR-test a useful tool when differentiating intra-articular hip pain from extra-articular.

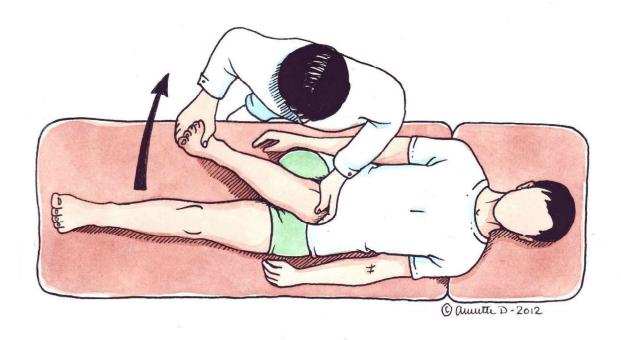

Figure 1. Depicting the execution of the Flexion-adduction-internal rotation-test with the subject in supine position. *Provided by Mikael Sansone*.

The FABER test is performed with the patient in supine position and involves flexion-abduction-external rotation where the examiner applies gentle force. The combined movement is thought to be more sensitive for pistol grip-deformity, a variant of cam lesion, located more laterally in the head-neck-junction than the typical cam lesion. The test is considered positive if the patient experiences familiar pain and/or there is a decreased range of motion. When discriminating intra- from extraarticular pain FABER had a sensitivity of 0.6 while specificity was 0.18 [19]. The FABER distance test is performed in the same manner but without the examiner applying any force, the distance from the lateral knee to the examination table is measured when the leg has come to rest. Phillippon et al showed that the FABER distance test

has a sensitivity and specificity of 0.85 respectively 0.14, but states that the "value of the FDT to diagnose cam FAI is unclear" [20].

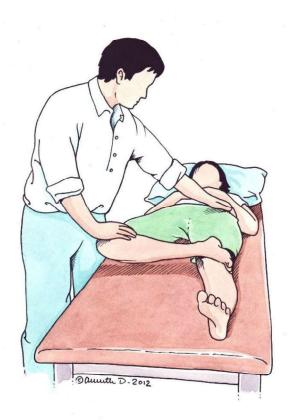

Figure 2. Image depicting the execution of the Flexion-abduction-external rotation-test with the subject in supine position. Evaluating posterior impingement. *Provided by Mikael Sansone*.

Another important tool in the clinical examination of a potential FAIS is the usage of intraarticular injection of anaesthetics. Martin et al evaluated the degree of pain relief when the patient was exposed to the combination of lidocaine, bupivacaine with triamcinolone. The degree of pain relief was compared to MRA-findings, which showed that 57 % with labral tears experienced at least 50 % relief [19]. Revaluation of hip pain is preferably done within 2 hours post-injection.

A clinical assessment of a possible symptomatic FAIS ought to include radiology. The bony structures are well depicted with a plain radiograph. The initial imaging require both an AP-and lateral-projection of the hip and pelvis, whereas soft tissue damage is depicted through cross-sectional imaging [8]. The hip is not to be depicted in a neutral position but is to be modified depending on the projection. AP-projection require either Lauenstein projection with the hip adducted 45° flexion and 45° abduction or a Dunn view with 45° hip flexion and 20°

abduction. Cross-table projection is performed with the symptomatic hip in 15° external rotation while the contralateral hip is flexed beyond 80°.

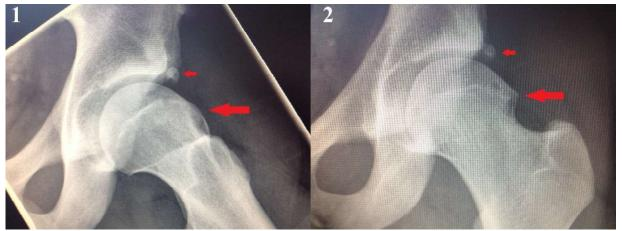

Figure 3. The plain radiographs depict the osseous deformities seen in Femoroacetabular impingement-syndrome. Both images are of left hips. Image 1. (Lauenstein projection): small arrow indicates a pincer-deformity, while the large arrow indicates a cam-deformity. Image 2. (Anteriorposterior-projection, neutral hip): small arrow indicates another pincer-deformity, while the large arrow indicates a pistol grip-deformity. *Photos provided by Mikael Sansone*.

The alpha angle is a means of quantifying the size of the cam deformity but has no value in differentiating symptomatic patients from the asymptomatic. The angle is measured by the angle created by the interception of a line drawn along the femur shaft through the center of the femoral head, and a line drawn from the most proximal part of the cam deformity through the same point in the femoral head [21]. There is no consensus of a positive alpha angle as the upper limit is about 50-55°. The difficulty to set an upper limit is mainly due to two factors: 1) the alpha angle varies with the rotation of the hip [22] 2) symptomatic FAI is due to a dynamic interaction between the femur neck, acetabulum and associated soft tissues [8].

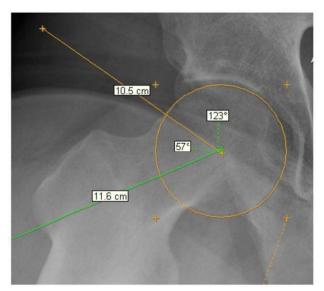

Figure 4. Anteriorposterior-radiograph of a right hip with borderline CAM-deformity av de alpha angle is 57°. The orange arrow originates from the center of the femoral head and through the point at which the femoral neck diverges from a perfect circle. *Re-used with permission from Springer Nature: Ratzlaff et al. The validity of a non-radiologist reader in identifying CAM and pincer femoroacetabular impingement (FAI) using plain radiography; Rheumatol Int 2016; 36(3): 371-6 https://doi.org/10.1007/s00296-015-3361-7*

The cross-over sign is identified in an AP-projection of the hip and pelvis. It is a sign of partial acetabular retroversion, where the most anterior portion of the acetabular rim has more lateral placement than the posterior acetabular rim. This creates a figure of eight on the plain radiograph [23].

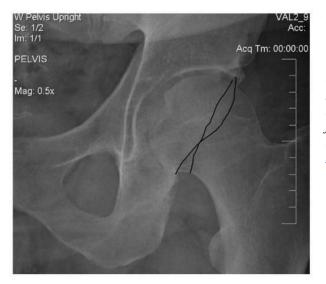

Figure 5. Anteriorposterior-radiograph of left hip showing positive cross over-sign. Each of the black lines indicate the contour of the posterior respectively anterior acetabular rim. The midway interceptions create a figure of eight. Re-used with permission from Springer Nature: Ratzlaff et al. The validity of a non-radiologist reader in identifying CAM and pincer femoroacetabular impingement (FAI) using plain radiography; Rheumatol Int 2016; 36(3): 371-6 https://doi.org/10.1007/s00296-015-3361-7

Posterior wall sign is present in hips with global acetabular retroversion and is depicted in a plain radiograph with an AP-projection of the hip and pelvis. The radiographic finding is that the centre of the femoral head is located laterally to the posterior acetabular rim due to insufficient acetabular posterior coverage of the femoral head [24]. The posterior wall sign may be hinted in Figure 6.

Another means of visualizing a precondition for FAIS-syndrome is the lateral center edge angle. This angle is formed out of a strictly vertical line and one drawn from the center of the femoral head to the most lateral edge of the acetabular rim. [25]. The lateral center edge angle can be depicted in an AP-projection with a neutral pelvic position in a plain radiograph. Normal morphology should generate an angle of 20-40°, whereas above 40° could be interpreted as a positive sign for pincer morphology [26].

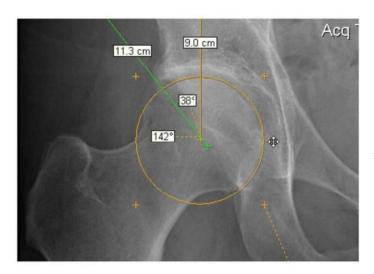

Figure 6. Anteriorposterior-radiograph of right hip with a upper limit lateral center edge angle (38°). Posterior wall-sign is also hinted as the center of the circle is located laterally to the lateral contour of the posterior acetabulum. Re-used with permission from Springer Nature: Ratzlaff et al. The validity of a non-radiologist reader in identifying CAM and pincer femoroacetabular impingement (FAI) using plain radiography; RheumatolInt 2016; 36(3): 371-6

https://doi.org/10.1007/s00296-015-3361-7

Herniation pits appear on a plain radiograph as oval radiolucency with sparse peripheral zone of sclerosis, most commonly found on the femoral neck [113] Herniations pits is a debated indicator for FAIS as different studies suggest varying correlation between these two conditions. The result varies with the clientele and the imaging technique [27, 28]. Herniation pits as an indicator for FAIS is best applied when using CT on patients with mechanical hip dysfunction, as Ji et al. suggests a significant correlation on this clientele, while also reporting a higher prevalence amongst pincer-type FAIS [28].

3.2.1.4 Treatment

The treatment of FAIS consists of different combinations of conservative therapy, surgery and rehabilitation [8]. More research is needed to compare the different treatment strategies, as there is limited evidence of superiority. Griffin et al. compared arthroscopic intervention to conservative treatment 12 months after randomization, which suggests that both alternatives provide significant results, but that arthroscopy is superior to conservative care [31]. The Warwick agreement on FAIS [8] states that advanced FAIS ought to be treated in a multidisciplinary setting with access to all the available treatment options.

Conservative care is led by physiotherapists and includes a package of patient education, adaptation of lifestyle and activity, watchful waiting and pharmaceuticals [8, 32]. Preferred pharmaceuticals are non-steroidal anti—inflammatory drugs or intra-articular injections of steroids. The adaptation of lifestyle foremost includes exercise with the key features of individualization, progression and supervision [32].

Surgery is the means to restore hip morphology, thus creating a hip motion without impingement. CAM-morphology is most often reshaped into a morphology with a lesser alpha angle, whereas pincer is corrected by trimming and/or reorienting of the acetabulum. If there is simultaneous damage to the cartilage or labrum they can be corrected by resection, reparation and reconstruction [8]. Matsuda et al. compared open dislocation, mini-open and arthroscopic surgery for FAIS [33] and concluded that open dislocation is associated to a relatively high rate of major complications, due to primarily trochanteric osteotomy-related issues; mini-open is associated to damage to the lateral femoral cutaneous nerve; whereas arthroscopy is equal or superior to both options in terms of both surgical outcomes and complications rates.

The following arthroscopic correction of FAI-morphology is used at Ortho Center, Gothenburg [34]. The patient is either fully sedated or in spinal analgesia and placed in supine position on a traction table. Access to the hip is provided by an antero-lateral portal (anterior to trochanter major) and a mid-anterior portal (distal and medial to the antero-lateral portal). The peripheral compartment is accessed through a ligament-sparing capsulotomy, parallel to the fibers of the ileo-femoral ligament while minimizing the transverse cut. Pincer is preferably removed using a technique that remodels the acetabular rim without chondral-labral separation i.e. over-the-top [35], where the burr is placed is placed in the peri-labral sulcus. Small resections of the acetabular rim allow for the labrum to be left in-situ, whereas larger resections require for the labrum to be reattached using suture anchors. CAM-deformities are corrected by initially removing the overlying cartilage and then removing the bony deformity using the burr. A dynamic assessment using intra-operative fluoroscopy ensures the reshaping of the femoral neck into a cylindrical form and elimination of identifiable impingement.

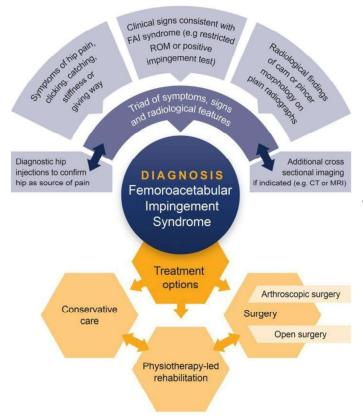

Figure 7. Flow chart when dealing with patients suffering from potential Femoroacetabular impingement-syndrome. The grey area signifies diagnostic testing. The black arrows indicate alternative pathways when dealing troublesome diagnostics. The grey-blue area signifies the diagnostic criteria for Femoroacetabular impingement-syndrome. The yellow area signifies the different treatment options. Re-used with permission from BMJ Publishing Group Ltd: Griffin DR, Dickenson EJ, O'Donnell J, et al. The Warwick Agreement on femoroacetabular impingement syndrome (FAI syndrome): an international consensus statement. British Journal of Sports *Medicine 2016; 50(19):* 1169-76.

<u>http://dx.doi.org/10.1136/bjsports-2016-</u> 096743

3.2.1.5 Outcome

Sansone et al. recently published an article presenting the PROMs from the 2-year follow-up after hip arthroscopy [36]. The study presents significant improvements throughout all outcomes. Included outcome measures will be presented below.

The International Hip Outcome Tool (iHOT-12) [83] evaluates the patient's quality of life regarding the hip using a 12-item questionnaire. The patient answers each question by marking a visual analogue scale between two opposing statements. The score is presented as the mean, providing a figure between 0-100. That patients treated at Ortho Center experienced a mean improvement score of +23 (p < 0.05), thus indicating that the patients' overall hip-related quality of life (QoL) improved due to surgery.

The European Quality of Life Questionnaire (EQ5D-5L) [84] consists of descriptive system and a visual analogue scale by which the patients estimated their quality of life. The score of each descriptive dimension is converted into an index, where a higher index indicates lesser

QoL. The VAS-score is presented in a 0-100 scale, 100 representing "The best health you can imagine". Sansone et al. found that the descriptive index-change was -0.17, whereas the VAS -change was +0.08. Both changes indicate increased QoL due to hip arthroscopy.

The Copenhagen Hip and Groin Score (HAGOS) [85] has 5 subscales covering symptoms, pain, function in daily living, function in sport and recreation, participation in physical activities and hip and/or groin related QoL. HAGOS utilizes Likert scales, where the patient is to choose one amongst five alternatives and includes 37 items. Each alternative corresponds to scores between 0-4, where 0 indicates no problem. The sum of each dimension is transformed into a 0-100 scale using a specific formula for each dimension. 0 represents extreme problems whereas 100 represents no problems. The patient is only to consider the past week when filling out the questionnaire. The following subscale-changes were significant: symptoms (+18), pain (+20), daily activity (+18), sports (+25), physical activity (+28) respectively QoL (+25).

VAS of overall hip function improved significantly with 21 points.

Hip Sports Activity Scale (HSAS) grades the patient in an activity level from 0-8, the higher the level the more the patient is engaged in hip-stressing activities [37]. HSAS-change in the 2-year follow up was 0.7. The authors suggest that the modest effect could due to that the subjects could be inclined to maintain their activity level despite increased QoL.

There seems to be no bony regrowth of a corrected cam-morphology [11]. The revision rates for the arthroscopic correction of FAI-syndrome are 3-9 % [38]. The main causes for revision surgery seem to be unaddressed or under-resected cam- or pincer-morphology. Resection of pincer-morphology is three times more likely during revision surgery compared to the primary surgery. If revision surgery was performed, it was performed 25.6 months after the primary surgery [39]. Other causes for revision surgery are a tight psoas tendon or failed labral repair [40].

Complications are relatively rare with a rate of 1.4 %, known complications are transient neuropraxia, portal hematoma, portal bleeding, infection or trochanteric bursitis [41]. The serious and permanent complications are rare with a rate of 0.5 % including avascular necrosis or severe scuffing of the femoral head [42]. There are also known cases of femoral neck fractures due to overly aggressive CAM-resections or notching, causing a weakening in the

femoral neck [114] A review compared heterotopic ossification when NSAID was administered post-surgery to when no NSAID was administered and this suggest that the incidence was 3 % respectively 13 % [45].

Known risk factors for revision surgery or poorer outcome include acetabular over-coverage, pistol grip-deformity, pre-operative osteoarthritis and hip dysplasia [43, 44]. The two latter are to be considered relative contra-indications, with total hip arthroplasty as an alternative to both arthroscopy and open surgery [44].

3.2.2 Labrum injury

3.2.2.1 Aetiology

Beaule et al. proposed that labral injury should be categorized into one out of four groups 1) Traumatic 2) Congenital, due to acetabular dysplasia 3) Degenerative 4) Femoroacetabular impingement [47]. Labrum injury in the hip is closely associated to bony abnormalities [48]. This was suggested in a retrospective study of conventional radiographies amongst patients with labral pathology, which found that 87 % of patients with labral pathology had a simultaneous bony abnormality. This opposed the idea that labrum injury was mainly caused by traumatic events such as hip dislocation [49], while also suggesting an alternative aetiology to a former idiopathic form of labral injury [47, 50]

3.2.2.2 Epidemiology

Acetabular labral tears are common amongst the young adult asymptomatic population, with a prevalence suggested to be 38.6 % [51]. The prevalence amongst the general population is thought to be 5-6 %, whereas dancers could have a prevalence as high as 23.5 % [52].

3.2.2.3 Symptoms & clinical findings

The onset of symptoms is often insidious with pain in the hip, gluteal or trochanteral that progress with mechanical loading of the hip [47]. Even though labral tears have been historically viewed as caused by traumatic events, there are relatively few traumatic events in groups with labral tears. Burnett et al. performed a retrospective study where 60.6 % was associated with low-energy trauma, whereas 0.909 % were associated with major trauma [53].

Mechanical symptoms such as unpredictable locking of the hip and painful clicking are also associated to labral tears [55].

Arthroscopic classification of the labral injury depends on the morphology of the lesion. Lage et al. proposed the following classification of labral tears shown in figure 8. [50]. Radial flaps are often discrete disruptions the free margin of the labrum, most common lesion (56.8 %). Radially fibrillated lesions have a hairy appearance at the labrum's free margin, second most common lesion (21.6 %). The longitudinal tears appear at the labrum's periphery most often at the insertion, third most common lesion (16.2 %). Unstable tears do not have a specific pattern but cause instability in the hip, least common (5.4 %).

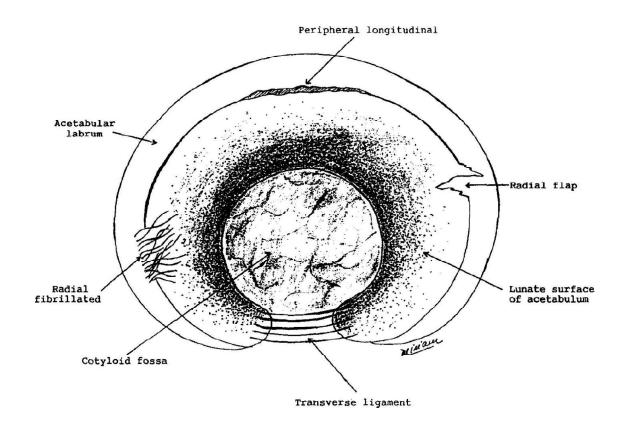

Figure 8. Illustration of the different classes of labral tears. *Re-used with permission from Elsevier: Lage, Lafayette A. et al. The acetabular labral tear: An arthroscopic classification. Arthroscopy 1996; 12(3): 269 – 27 https://doi.org/10.1016/S0749-8063(96)90057-2*

Another classification of labral tears is based on the location, being classified as anterior, posterior and/or superior/lateral [54]. The most common sites of labral lesion are the anterior, anterior-superior or superior regions [55]. The following two manoeuvres are adequate when differentiating an anterior labral tear from a posterior [55]. Identifying an anterior tear: bring

the hip into flexion, external rotation and full abduction, followed by a combined extension and internal rotation. The test is positive for anterior tear if pain is provoked during shift. Identifying a posterior tear: bring the hip into full flexion, internal rotation and adduction followed by bringing the hip into combined extension, abduction and external rotation. The reproduction of pain is positive for a posterior tear.

Plain radiography of the hip could be used to identify conditions predisposing labrum injury but cannot identify a labrum tear. Nevertheless, an AP- and lateral view of the hip and pelvis evaluation any bony abnormalities ought to be included when diagnosing a potential labral tear [47, 55]. In order to make a full pre-operative evaluation of the potential labrum lesion an MRA is needed. MRA is an invasive technique utilizing a gadolinium-based contrast that is injected in the hip. The contrast will fill any potential tears, leading to an increased signal from these areas [47, 55]. Figure 9. shows an MRA of a hip with a labral tear. The accuracy and specificity vary from studies, all studies suggest that both are above or equal to 90% [47, 55].

Hip arthroscopy is considered the gold standard for detecting labral tears [47, 55].

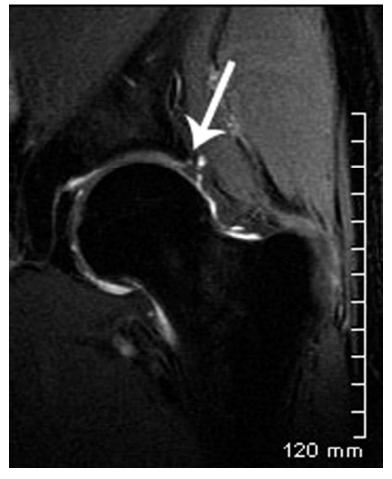

Figure 9. Magnetic resonance arthrography of a hip joint. Coronal view. Arrow indicating a labral tear at the chondrolabral junction. Re-used wth permission from Wolters Kluwer Health, Inc: Beaulé et al. Acetabular Labral Tears J Bone Joint Surg Am 2009; 91(3):701-10. DOI: 10.2106/JBJS.H.00802

3.2.2.4 Treatment

Surgical correction could be performed open, mini-open of arthroscopic [57]. Arthroscopic access to the hip has been described above, excluding distraction as it is not needed to correct labral tears. Most knowledge of surgical treatment of labral tears derive from studies regarding FAIS. Espinosa et al. performed a study comparing cohorts either receiving labrum resection or reattachment following trimming of the acetabular rim or femoral osteochondroplasty [56]. The group receiving labrum reattachment recovered faster and had better clinical results indicating that reattachment is the preferred option [56], which align with a result from a more recent systematic review [57]. Whether or not the labrum will be subject to suturing with anchors, reconstruction or debridement depend on the morphology, location, overall labral quality, in the labrum is stable, and if there is a previously failed labral repair [59].

Surgical correction of labral tears seldomly only involve labral reattachment or debridement, but also correction of the underlying bony abnormality [47].

3.2.2.5 Outcome

Renouf et al. evaluated PROMS 1.7 years subsequent to arthroscopic labral repair using the iHOT-33 [58], an extended version of the iHOT-12 that is used in Gothenburg. The study suggest that labral repair could improve the PROMs in this middle-aged group with isolated labral tear and without any bony deformities in the hip. Renouf et al. had the following mean changes: Symptoms & functional limitations +32.0 (p = 0.019); Sports & recreational activities +31.6 (p = 0.020); Job-related concerns +33.9 (p = 0.020); and Lifestyle concerns +33.9 (p = 0.020). A high score in Sports & Recreational Activities indicate the patient's ability to participate in such activities, whereas a high score in the other sections indicate a lack of concerns. The maximum score is 100.

Lee et al. recently published a study of outcome following arthroscopic labral repairs associated with FAI-syndrome, with a mean post-operative follow-up at 92.4 months. The radiological follow-up did not show a non-significant progress in Tönnis grade when comparing the hips pre- and post-operatively, that showed 0.51 respectively 0.67 [60]. Preoperative Tönnis grade 2 is associated with a poorer PROMS 5-years after arthroscopic labral repair [61].

3.2.3 Cartilage lesions

3.2.3.1 Actiology

Most chondral lesions of the hip occur in the acetabular side as 59 % of defects are in the anterior acetabulum, whereas 24 % occur in the superior acetabulum [62] and are often associated to labral tear [63]. Chondral lesions of the hip most often result due to mechanical overload, there are many conditions that increase the susceptibility for chondral lesions, such as FAI-syndrome or hip dysplasia [64, 66].

Several classification systems of chondral lesions have been described [64]. Ortho Center, Gothenburg, employ Konan's chondral classification, which relies on severity and size of the lesion. The size of the lesion is put into relation to the distance between the labrum and acetabular (Cotyloid) fossa [64]. Different degrees of severity: 0) Normal 1) Wave sign 2) Cleavage tear 3) Delamination 4) Exposed bone. Different sizes: A) <1/3 the distance B) 1/3-2/3 the distance C) >2/3 the distance. There is an expanded version of Konan's system that is better fitted for FAI-syndrome that also consider the involved acetabular region [65]. This expanded version is not used in Gothenburg.

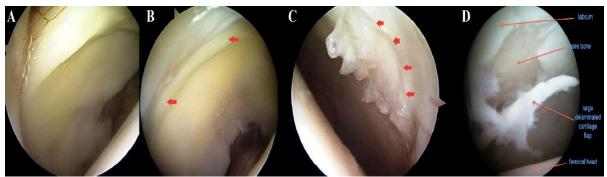

Figure 10. Arthroscopic views of different cartilage lesions in the hip. Note that Konan grade 2 is not represented above. A) Konan grade 0, normal hip B) Konan grade 1, arrows indicate wave sign C) Konan grade 3, arrows indicate delamination D) Konan grade 4. *Provided by Mikael Sansone*.

3.2.3.2 Epidemiology

Suarez-Ahedo et al. [67] performed a cross-sectional study evaluating intra-operative findings of chondral lesions amongst patients with hip pain. Only 18.4 % of the included subjects had normal cartilage. FAIS, labral tear and ligamentum tear were the most common findings amongst the group with chondral lesions.

A study by Shibata et al. [68] suggests that different predisposing conditions create distinct patterns of chondral lesions. The group compared patients with and without hip instability, showing that patients with hip instability are more likely to have chondral defects 2-4 o'clock or 11-1 o'clock, whereas patients with FAIS had chondral defects located 11-3 o'clock.

3.2.3.4 Symptoms & clinical findings

The most typical symptom is pain during both passive and active movement in the hip, but this symptom is rather a sign of labral or chondrolabral engagement as the hip cartilage lack nociceptors [69, 70]. Common mechanical symptoms are clicking and locking of the hip [64] but lack specificity as they are also common in conditions such as FAI syndrome or labrum lesions, which may co-exist with a cartilage injury. Dallich et al. [63] suggests that the clinical assessment of possible cartilage lesions ought to follow a 21-step physical examination of the hip with the patient in standing, supine, prone and lateral positions [71]. This is due to cartilage lesions possibly being secondary to a wide array of pre-existing conditions.

A plain radiograph is used to identify bony abnormalities and to evaluate potential narrowing of the hip joint space or other stigmata of osteoarthritis [64]. In order to evaluate soft tissue a CT- or MR-arthrography is needed. Whether MRA is superior to CTA is debateable [72, 73]. MRA seems to be the more popular alternative with CTA as an adequate alternative when MRA is not suitable [72, 73].

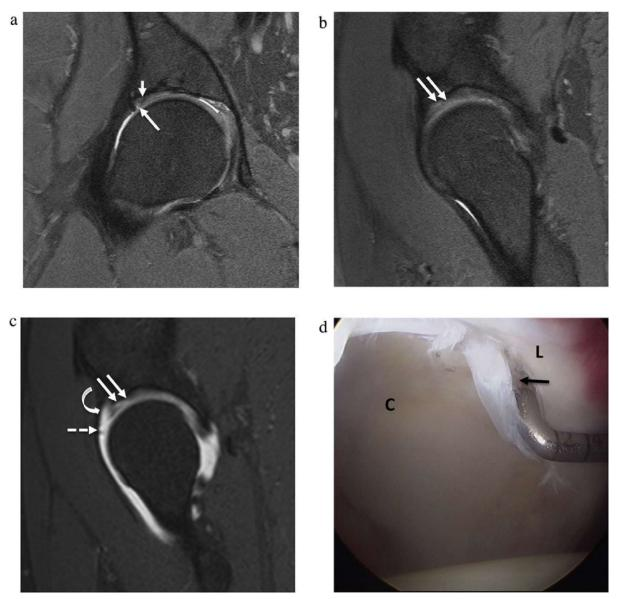

Figure 11. Full-thickness chondral lesion in 52-year old male with Femoroacetabular impingement. a) 3T non-contrast magnetic resonance in coronal view: long arrow indicating separation, while the short arrow indicated fraying b) High resolution-proton density with fat suppressed in a coronal view: the arrows indicate a hyperintense signal suggesting a complete chondral lesion c) T1 wi fat suppressed magnetic resonance arthrography in a sagittal view: Long arrow showing the medium filling the cartilage lesion; curved arrow indicate a perilabral recess; dashed arrow indicate an artefact due to an intra-articular air bubble d) arthroscopic view of the same joint: arrow showing a tear at the chondron-labral transitional zone. *Re-used with permission from Elsevier: Crespo- Rodríguez et al. The diagnostic performance of non-contrast 3-Tesla magnetic resonance imaging (3-T MRI) versus 1.5-Tesla magnetic resonance arthrography (1.5-T MRA) in femoro-acetabular impingement; Eur J Radiol 2017; 88: 109-16: DOI: 10.1016/j.ejrad.2016.12.031*

Palmer et al. [74] suggest that delayed gadolinium enhanced magnetic resonance imaging of cartilage (dGEMRIC) could have a role in predicting cartilage damage caused by cam deformity and the development of osteoarthritis. dGEMRIC is not considered a routine practice when evaluating chondral lesions in Gothenburg.

3.2.3.5 Treatment

Dallich et al. propose the consideration of the two following algorithms when deciding upon the most suitable surgical approach [64]. Oliver-Welsh have suggested a general treatment algorithm for treating chondral lesions in the knee [75], which considers pain, dysfunction, activity-level, size and concomitant pathologies in the same joint. The different surgical modalities are chondroplasty, microfracture with or without mononuclear concentrate in a platelet-rich plasma, grafts, chondrocyte implantations. The other algorithm is proposed by el Bitar et al. and is created for chondral lesions in the hip and distinguishes between lesions in the femoral head and acetabulum [76]. Included treatment modalities for the acetabulum: microfracture and total hip arthroplasty. Included treatment modalities for the femoral head: microfracture, sutures, grafts and total hip arthroplasty.

The clinics in Gothenburg solely use microfractures and are reserved for larger lesions. There are some prospects to widen the arsenal to also include grafts. Non-operative treatments are the same as for labral injuries including intra-articular injections of cortisone, oral NSAIDs and physiotherapy [77].

Microfracture is a technique that utilizes the stems cells in the underlying bone marrow and blood to form new cartilage. The procedure is initiated with debridement of cartilage and the superfical calcified bone layer followed by drilling or tapping 3 mm wide and 6 mm deep holes with 3 mm distance between the holes [78]. The procedure may also be performed by drilling the holes.

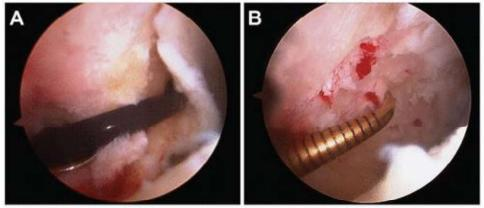

Figure 12. Intraoperative view of A) debridement of chondral defect B) microfracturing the exposed bone by tapping the holes. Re-used with permission from SAGE Publications: Trask et al. Analysis of the Current Indications for Microfracture of Chondral Lesions in the Hip Joint. Am J Sports Med 2016; 44(12): 3070-6: DOI: 10.1177/0363546516655141

3.2.3.6 Outcome

There are some risks to microfracture such as ossification, fragility and poor quality of the new tissue with an inclination to breakdown [64, 79]. There is an increased risk of poor outcome on osteoarthritis-patients with Tönnis grade 3 and above, which was suggested after comparing FAI-groups with and without osteoarthritis [80].

Marquez-Lara et al. performed a systematic review of arthroscopic management of hip chondral defects [81]. This review suggests 4 postoperative outcomes: 1) 77-95.8% of elite athletes return to their preinjury level of play before the end of next season 2) 12.1% of patients underwent second look arthroscopy due to continued pain, discomfort or mechanical symptoms 3) 0.5-8.9% of patients received a total hip arthroplasty (THA) or resurfacing 8-18 months after surgery, most patients had signs of osteoarthritis 4) Significant improvement in PROMs compared to preoperative scores.

Complications due to hip arthroscopy when correcting chondral lesions are similar to those found when correcting FAI-syndrome [82].

3.2.4 Snapping hip syndrome

3.2.4.1 Aetiology

Snapping hip syndrome (SHS) is categorized into intra-articular, internal and external, which is determined by the anatomical location of the pathology. SHS in most commonly an overuse phenomenon, thus its nickname dancer's hip, in combination with predisposing conditions such as tightness in the iliotibial band or the associated muscles [86]. Intra-articular SHS could theoretically be caused by any derangement in the hip joint [89].

Internal snapping hip syndrome (ISHS) is most commonly caused by a mechanical conflict between the iliopsoas tendon and underlying bony structures, such as the anterior portion of the femoral head or the iliopectineal eminence [82, 86]. The motion that most often triggers the snapping is the transition from above 90° hip flexion into extension [82]. Other potential causes are paralabral cysts or a bifurcation in the iliopsoas tendon. 50 % of ISHS appear simultaneously as an intra-articular pathology [86].

External snapping hip syndrome (ESHS) is mainly due to the iliotibial band, fascia lata or gluteus maximus applying stress to the greater trochanter upon flexion, extension and internal rotation in the hip [86], which may trigger trochanteric bursitis [82]. There have been cases of ESHS following trauma, THA (coxa vara) or rarer osteochondroma in the greater trochanter [86, 87].

3.2.4.2 Epidemiology

The prevalence is appreciated to be 5-10% of the general population, with the majority not experiencing any associated pain [86]. Affected groups are those involved in repetitive hip motions in competitive or recreational activities, with women being slightly more affected than men [86]. Recurring or persisting symptoms may persist, especially when the patient has an underlying pathology [82]. Winston et al. studied self-reported prevalence of SHS amongst elite ballet dancer, out of the population 91%, out of which 58% had painful-SHS, while 7% had to take time off due to pain [88].

3.2.4.3 Symptoms & clinical findings

Snapping or locking of the hip joint are the most characteristic symptoms. Intermittent symptoms are more common for intra-articular pathology. The patient is most often able to pinpoint or reproduce the snapping upon examination. A thorough palpation around the hip joint may identify the site of pathology by reproducing pain [89].

The motions that most often trigger ISHS is the transition from above 90° hip flexion into extension or from FABER-position into combined extension, adduction and internal rotation [82, 89]. There are two provocative tests for ESHS, with one being internally and externally rotating a both extended and adducted hip, while the other test is transitioning from hip flexion into extension and vice versa [91, 92].

The physical exam ought to include other hip-pathologies as SHS often has concomitant lesions associated to the hip. Examples are the gait test for Trendelburgs, Ober's test for iliotibial band tightness, or FADIR-test for impingement.

The diagnosis of SHS is clinical, thus no need to further access the hip by imaging. A plain radiograph could be used in order to rule out bony abnormalities such as coxa vara or hip

dysplasia [93]. Other potential imaging techniques but more suited for soft tissues are MRI, MRA and ultrasound for detecting tendinitis and bursitis [92, 94], or fluoroscopy for dynamic assessment during hip motion [93]. However, an MRI should proceed any surgical procedure in order to carefully identify relevant structures, which is part of the standard procedure at Ortho Center.

3.2.4.4 Treatment

The treatment of SHS is foremost conservative with stretching of involved muscles and tendons, physiotherapy, adaptation of activity, NSAIDs and/or intra-lesion injection of corticosteroids [82]. Strength based physiotherapy should apply eccentric exercises as these are shown to reduce pain and stimulate a more normal tendon structure [95]. Treatment of SHS should be initiated when the patient either experiences pain or mechanical symptoms, and not only due to snapping sounds or sensations [86].

SHS can be corrected via both open and arthroscopic intervention. The latter intervention being favourable as it is associated with less post-operative pain, less scaring and fewer complications than open surgery [96].

Surgical techniques when correcting ESHS most often include IT-band Z-plasty shown in figure 13. [97]; or creating a diamond shaped IT-band defect by resection shown in figure 14. [98]. Both procedures may be combined with bursectomy of the affected bursa. Portal placements are 3 cm superior respectively below the greater trochanter with the patient placed in lateral decubitus position [98].

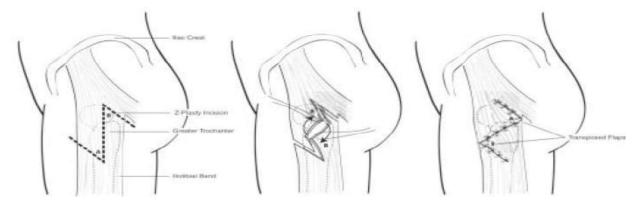

Figure 13. Schematic view of the process of Z-plasty when treating external snappning hip syndrome due to iliotibial-band tightness. *Re-used with permission from SAGE Publications: Provencher et al. The Surgical Treatment of External Coxa Saltans (the Snapping Hip) by Z-Plasty of the Iliotibial Band. The American Journal of Sports Medicine 2004; 32(2); 470–6. DOI: 10.1177/0363546503261713*

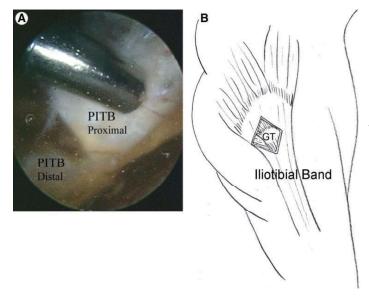

Figure 14. Producing a diamond shaped defect in the iliotibial-band thus exposing the trochanter and diminishing the mechanical conflict at this point. A: arthroscopic view. B: schematic view. PITB -Proximal iliotibial-band". Re- used with permission from Elsevier: Ilizaliturri et al. Endoscopic Iliotibial Band Release for External Snapping Нір Syndrome. Arthroscopy 2006; 22(5); 505-10: DOI:10.1016/j.arthro.2005.12.030

Surgical correction of ISHS is achieved by either fractional lengthening or the complete release of the iliopsoas-tendon [99]. Fractional lengthening of the iliopsoas-tendon may be performed via the central compartment by a medial capsulotomy. The lengthening is performed in level with the joint line in the portion consisting of only tendon and no muscles [100]. Complete release is performed at the lesser trochanter and requires that a third portal anterolateral is established [103].

3.2.4.5 Outcome

Both described techniques when dealing with ESHS are adequate, but Z-plasty is associated with mild to moderate abductor weakness, thus not an appropriate alternative when treating athletes [97].

Partial lengthening of the iliopsoas-tendon is associated with 82-91.7% resolution of symptoms [101, 102] and considered equal to complete release of the iliopsoas tendon [104]. Although there are some complications that are more associated to each technique. Partial release is more likely to interact with the femoral nerve due to its closer proximity, while complete release is more associated to hip flexor weakness [104].

4. Method

4.1 Overview

The primary aim of this study is to compare potential outcome differences between the Responders and the Late-responders. The secondary aim is to compare Baseline characteristics.

An update application was approved by the Ethical Committee (D-number: 2019-02990). The update regarded a prior ethical permission to keep the Hip registry that was approved by the local ethical committee in Gothenburg (D-number: 071-12). The main ethical consideration was contacting a group of individuals that potentially have no interest in further participation in the Hip Registry, thus bothering them by establishing contact. Another ethical consideration accessing the patients' journals. Written consent was provided by the Head of Operations at Ortho Center.

This is a prospective non-response study of patients treated with a primary hip arthroscopy at Ortho Center, Gothenburg, during 2015 or 2016. Six different orthopaedic surgeons participated in the procedures. The experience of the surgeon varied, but a lesser experienced surgeon always had an experienced supervisor. The following inclusion criteria were used: 1) Have applied the pre-operative questionnaires 2) Have not responded to the 24-month follow- up 3) 18 years old or above when collecting 24-months PROMs 4) No revision surgery later than 2016 5) No following hip arthroplasty 6) Accepted to participate in the study 7) Being able to fill in the questionnaires during the collection of data. Criteria no. 2 does not apply to the control group, composing of the response group.

4.2 Collecting data

The patients amongst the Late responders were mainly contacted by phone, when there was no success in establishing contact an e-mail was sent to the patients. The e-mail encouraged the patients to participate in the study and provided a link to the online questionnaires. All participants performed the survey online. The collection of data was performed during July 2019.

Prior to attempting to establish contact with the sample (late-responders) they were selected by comparing the pre-operative PROMs with the 24-months PROMs. Those missing in the 24-

months follow-up were then controlled in the journals at Ortho Center, thus ensuring that they fit the study's criteria. The same procedure was applied to the control group.

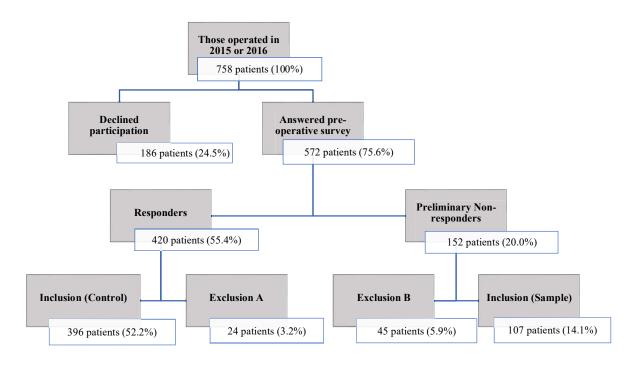

Figure 15. Flow chart illustrating the selection process, thus creating the sample respectively control. The first exclusion depended on wheatear or not they had responded to the pre-operative surgery or not. The second exclusion amongst the Responders was mainly due to either previous or subsequent hip surgery. While the second exclusion amongst the preliminary Non-responders was mainly due to either being able to establish contact or subsequent hip surgery.

Table 1. Exclusion A & B			
Cause leading to exclusion	Response no. (%)	Prel. Non-Response no. (%)	
Subsequent Hip Surgery	12 (2.9)	12 (7.9)	
Prior Hip Surgery	11 (2.6)	0	
Failed to respond to questionnaires	NA	10 (6.6)	
Not able to establish contact	NA	15 (9.9)	
Other	1 (0.2)	8 (5.3)	

Presenting the top causes leading to exclusion, not including patients not responding to the pre-operative surgery. 'Other' include rare causes leading to exclusion. The not applicable (NA) for the Response group are due if they were to fall under that category, then they would have qualified for the Preliminary Non-response group. Percentage is based on the Response respectively Preliminary Non-Response group.

The PROMs included in this study are HAGOS, HSAS, iHOT-12, ED-5Q-5L, a VAS regarding overall hip function and a global assessment regarding satisfaction with the procedure. The following demographics were agreed upon: 1) Diagnosis at the time of surgery 2) Intra-

operative findings of chondral lesions 3) Age 4) Gender 5) Body Mass Index (BMI) 6) Duration of hip symptoms. These were collected via the operative sheets that the surgeon fills in upon completion of surgery.

4.3 Statistical analysis

There were some cases of mismatch when comparing pre- and post-operative PROMs. This was either due to patients misinterpreting the instructions and filling in one questionnaire for each hip when being bilaterally operated, or failure to fully complete both or either of the surveys. Upon mismatch between the number of pre- and post-operative surveys the fewer one was duplicated and matched with corresponding follow-up. There were some exclusions of individual PROMs when there was partly missing data in either the pre- or post-operative questionnaires. This exclusion was due to investigating the change in PROMs, which should be better represented by this method.

Statistical analysis for baseline characteristics. The following results were calculated by a statistical advisor using Statistical Analysis System version 9.1 for windows. For comparison between groups Fisher's Exact test (lowest 1-sided p-value multiplied by 2) was used for most dichotomous variables and the Fisher's Non-Parametric Permutation Test was used for most continuous variables. The confidence intervals for dichotomous variables are the unconditional exact confidence limits. If no exact limits could be computed, then the asymptotic Wald confidence limits with continuity correction was calculated instead. The confidence interval for the mean difference between groups is based on Fisher's non-parametric permutation test.

Statistical analysis for outcome measures. The following results were calculated by a statistical advisor using Statistical Analysis System version 9.1 for windows. When comparing the outcomes between the two groups Fisher's Exact test (lowest 1-sided p-value multiplied by 2) was used for dichotomous variables and the Fisher's Non-Parametric Permutation Test was used for continuous variables. The confidence interval for dichotomous variables is the unconditional exact confidence limits. If no exact limits could be computed the asymptotic Wald confidence limits with continuity correction were calculated instead. The confidence interval for the mean difference between groups is based on Fishers non-parametric permutation test.

The following results were calculated by a student using IBM SPSS 25 for windows. Chi-square was used when comparing HSAS. Fisher's exact test was used when comparing the means Chondral lesions respectively Pathologies at surgery. The confidence intervals for the Chondral lesions respectively Pathologies at surgery were determined using Clopper-Pearson's exact method. The confidence intervals for HSAS were provided by the function 'Descriptive statistics' in IBM SPSS 25.

A *p*-value of 0.05 or less is deemed significant.

5. Results

5.1 Follow-up

Table 6. Outcome in PROMs				
PROM	N	Mean Diff.	95% CI	p-value
HAGOS - S	389, 100	-0.575	-5.248, 3.938	0.77
HAGOS - P	382, 107	-0.787	-5.407, 3.810	0.74
HAGOS – DL	382, 106	0.518	-4.797, 5.512	0.84
HAGOS - Sp	381, 106	-5.53	-11.46, 0.50	0.06
HAGOS - PA	379, 106	-3.72	-11.56, 4.34	0.37
HAGOS - QoL	379, 106	-1.87	-7.66, 3.80	0.54
EQ-5D	379, 106	1.09	-5.68, 8.24	0.72
EQ – VAS	378, 106	1.25	-3.31, 5.60	0.56
iHOT-12	374, 100	2.43	-7.66, 2.74	0.36
Hip – VAS	374, 103	2.13	-3.40, 7.79	0.46
Sat. with Op.	379, 105	-16.5	-26.6, -6.4	<0.05*

Hip and Groin Outcome Score (HAGOS); Symptoms (S); Pain (P); Daily living (DL); Sports (Sp); Physical Activity (PA); Quality of Life (QoL); Visual analogue scale (VAS); Satisfied (Sat.); Operation (Op.); International Hip Outcome Tool-12 (iHOT-12); Number (N); Difference (Diff.); Confidence interval (CI); Patient reported outcome measure (PROM); EQ (European Quality of life). Fisher's Exact test (lowest 1-sided p-value multiplied by 2) was used for dichotomous variables and the Fisher's Non Parametric Permutation Test was used for continuous variables. The confidence interval for dichotomous variables is the unconditional exact confidence limits. If no exact limits could be computed the asymptotic Wald confidence limits with continuity correction were calculated instead. The confidence interval for the mean difference between groups is based on Fishers non-parametric permutation test.

The mean Follow-up was 24.73 months [95% CI: 24.50, 24.96] for the Responders and 42.50 months [95% CI: 40.63, 43.15] for the Late Responders. As seen in Table 6. there are

^{* =} significant.

comparable outcomes at follow-up when comparing the scores. However, the Late responders were less satisfied with their operation at Ortho Center. The confidence interval for the outcome 'Satisfied with operation' is negative while all other confidence intervals spans beyond zero.

5.2 Baseline Characteristics

Table 2. Differences in general baseline characteristics				
	N	Mean	95% CI	p-value
Age at op. (years)	396, 107	4.10	1.51, 7.12	< 0.05*
Women (%)	396, 107	8.7	-1.1, 18.5	0.10
Height (m)	393, 105	-0.428	2.512, 1.554	0.63
Weight (kg)	393, 105	-1.86	-4.93, 1.03	0.22
BMI (kg/m²)	393, 105	-0.489	-1.183, 0.198	0.18
Bilateral op. (%)	393, 106	-9.4	-20.7, 1.8	0.10
Symptom duration (months)	364, 100	5.46	-9.74, 22.46	0.53

Operation – Op; Confidence interval – CI; BMI – Body mass index. A positive value indicates a greater mean amongst the Response group. For comparison between groups Fisher's Exact test (lowest 1-sided p-value multiplied by 2) was used for dichotomous variables and the Fisher's Non-Parametric Permutation Test was used for most continuous variables. The confidence interval for dichotomous variables is the unconditional exact confidence limits. If no exact limits could be computed the asymptotic Wald confidence limits with continuity correction was calculated instead. The confidence interval for the mean difference between groups is based on based on Fisher's non-parametric permutation test. *= significant.

As seen in Table 2, there is only one significant difference amongst the general baseline characteristics between the Responders and Late responders, which is age. This finding is solidified by a positive 95% CI.

Table 3. HSAS at baseline				
	N	Responders	Late Responders	p-value
		mean (95% CI)	mean (95% CI)	
HSAS-Now	374, 103	2.84 (2.62, 3.07)	2.97 (2.52, 3.42)	0.78
HSAS-Before	374, 103	5.40 (5.21, 5.49)	5.92 (5.53, 6.32)	<0.05*
HSAS-Young	374, 103	5.80 (5.61, 5.99)	6.42 (6.08, 6.76)	<0.05*

Hip Sports Activity Scale (HSAS). Possible scores are 0-8. * = significant. Significance was tested using Chisquare. The confidence intervals for HSAS were calculated using descriptive statistics in International business machines statistical package for social sciences 25.

Table 3. compares HSAS at baseline. Note that there was not a significant difference prior to surgery, while there were significant differences in the two groups level of activity before symptom onset and when the patients were young. However, the 95% CIs for the Late responders were rather wide which suggests that the effect size is rather moderate. Also note that the 95% CIs does not overlap for HSAS-Before and young, which further solidifies that these findings are significant. This finding proposes that the a more active population is more inclined to be lost to follow-up.

Table 4. Hip Pathologies at Baseline				
Diagnosis	Responders	Late Responders	p-value	
	% (95% CI)	% (95% CI)		
CAM	23.6 (20.1, 27.4)	29.1 (22.2, 36.9)	0.17	
Pincer	2.0 (1.0, 3.6)	1.3 (0.2, 4.5)	0.74	
CPD	68.1 (64.0, 72.0)	63.3 (55.3, 70.8)	0.29	
Internal Snapping Hip	0.6 (0.1, 1.6)	0.0 (0.0, 2.3)	1.00	
External Snapping Hip	2.0 (1.0, 3.6)	1.9 (0.4, 5.4)	1.00	
Labrum Lesion	6.8 (4.8, 9.3)	4.4 (1.8, 8.9)	0.35	
Osteoarthritis	9.9 (7.6, 12.8)	8.2 (4.5, 13.7)	0.65	
Other	2.2 (1.1, 3.8)	4.4 (1.8, 8.9)	0.40	

No missing values. Showing the percentage of hips with a certain diagnosis in each group. Examples of diagnoses included in the category 'Other': intra-articular free body, cysts, teres rupture and chondromatosis. CAM-pincer-deformity (CPD). Clopper-Pearson's exact method was used to determine the 95% confidence intervals (CI). Fisher's exact method was used to determine level of significance. * = significant.

There were no significant differences in Hip pathologies at baseline. This is further supported by overlap amongst all confidence intervals. The vast majority compromises of FAIS-patients with CAM and/or pincer, which also could have concurring hip pathologies. Other included

pathologies are rather rare in this study group, consequently leading to construction of the group 'Other'.

Table 5. Intra-Operative Findings of Cartilage Lesions at Baseline					
Konan	Responders	Late Responders p-valu			
	% (95% CI)	% (95% CI)			
0	10.5 (8.0, 13.4)	11.4 (6.9, 17.4)	0.77		
1a 1b 1c	9.4 (7.1, 12.2) 1.7 (0.8, 3.1) 0.4 (0.0, 1.3)	8.9 (4.9, 14.4) 5.1 (2.2, 9.7) 0.0 (0.0, 2.3)	1.00 <0.05* 1.00		
2	19.7 (16.4, 23.3)	25.9 (19.3, 33.5)	0.10		
3a 3b 3c	23.4 (19.9, 27.2) 5.0 (3.3, 7.2) 0.7 (0.2, 1.9)	22.8 (165, 30.1) 3.2 (1.0, 7.2) 0.0 (0.0, 2.3)	0.92 0.40 0.58		
4a 4b 4c	8.1 (5.9, 10.7) 2.8 (1.6, 4.5) 0.7 (0.2, 1.9)	9.5 (5.4, 15.2) 1.3 (0.2, 4.5) 0.0 (0.0, 2.3)	0,63 0.39 0.58		

Percentage of hips with certain types of cartilage lesions. Missing values: 136 (25.0%) hips amongst Responders and 31 (19.7%) hips amongst Late Responders. The missing values are either due to hips being difficult to partly distract; not necessary to evaluate the central compartment; or due to lack of data in hip protocols. Clopper-Pearson's exact method was used to determine the 95% confidence intervals (CI). Fisher's exact method was used to determine level of significance. * = significant.

Table 5. shows the intra-operative findings of cartilage lesions, graded according to Konan's grading scale of acetabular cartilage lesions. There is a rather noticeable number of missing values (136 hips, 25%), with an unknown impact on the results. However, the two groups are rather comparable in terms of cartilage status at baseline with one exception. The Late responders where more likely to suffer from Konan 1b lesions than the Responders. Please note that the confidence intervals for Konan 1b lesions overlap, which sheds great uncertainty on the significance test.

6. Discussion

The principal findings of this study suggest that the Gothenburg Hip Registry is not exposed to major confounders, as the Late responders have similar outcomes and baseline characteristics as the Responders. A grand total of 40 variables were assessed, whereas only 5 differences were deemed significant.

The Gothenburg Hip Registry have been providing researchers with data since 2011, and there have not been any attempts to study the potential effects of Loss to follow-up until now. It is only proper to perform a Non-response study as all of the registry's PROMs either have been or currently being tested for validity, responsiveness and reliability. Thus, ensuring appropriate data for research and further development of our knowledge surrounding hip disorders treated with Hip arthroscopy.

This study did find some significant differences in baseline characteristics. The mean age amongst the Late Responders were lower than amongst the Responders. A younger patient is associated with less damage to the articular cartilage, which is associated with superior outcome following Hip Arthroscopy when compared with those with more severe cartilage defect [105]. The effect of this association seems to have been nullified as Table 5. demonstrates that the Late Responders were more likely to have a cartilage defect at baseline. The association between age and loss to follow-up is consistent with other studies [7, 107, 108, 109]

Another significant difference was that the Late Responders were less satisfied with their operation, as seen in Table 6. Possible reasons could be due to frustration of the researchers contacting them; data dredging; dissatisfaction with peri-operative care; sample error; or unrealistic expectations on the surgical intervention. All stated reasons could be true to some extent. Sun et al. found an association between Patient satisfaction and age [115], which could explain why the slightly younger Late responders were less satisfied with their procedure. However, this study also suggest that the Late Responders were more engaged in physical activity before onset of symptoms, while finding no difference in physical activity at follow-up. This could be that the Late Responders benefitted less in terms of relative physical activity. Thus, possibly being more inclined to being less satisfied with their result. Nho et al. studied return to sports amongst a mixture of athletes undergoing Hip arthroscopy following FAI-syndrome. The study reported a 79% return to sports with a minimum follow-up of 1 year [106].

However, the concept of return to sports is somewhat wage and does not necessary mean that the performance at follow-up is comparable to that before symptom-onset or even provide adequate performance. The retrospective domains of HSAS are of uncertain clinical values as the CIs are rather broad, with the possibility of the Late responders being quite different from the Responders.

The impact of the significant differences could prevent a proper analysis of younger athletes with type 1b cartilage lesions, as these patients have a higher tendency to be lost to follow-up. A concern of unknown magnitude that might distort studies of return to sports as active patients seem inclined to drop out, while also distorting overall studies of Hip arthroscopy as it is fundamentally a Hip preserving intervention. Dwyer et al. has found associations between intra-operative findings of both acetabular and femoral cartilage lesions and subsequent THA at their 20-year follow-up [110].

7. Limitations

This study suffers from some limitations. Firstly, the Late responders differed from how we contacted the Responders. The Responders were only contacted by e-mail, while the Late responders were contacted through a mixture of phone calls, text messages and lastly e-mails. The implications of this methodological difference are unknown and has to the authors knowledge not been studied.

Due to ethical reasons, the 25.1% that initially declined participation in the Hip registry was not contacted as the patient is not to feel pressured into participating once they have declined. This is a major issue as all aspects surrounding these patients will remain unknown. The proportion of non-participants is possibly significant and plausible to influence studies as 20% loss to follow-up coexisting with follow-up bias is associated to underestimation of odds ratios [4].

This study examines the Late responders at a rather late stage, as there is a difference of 17 months in follow-up. This is a major flaw in the study design. A more appropriate approach would have been to contact the Late Responders 1 month following the last routine reminder was sent to the patient. Thus, minimizing differences in follow-up and consequentially making the two groups more comparable. However, Joseph et al. suggest that the post-operative improvement following FAIS-correction is non-existent when comparing the 12-months outcomes to outcomes at 24-months [112]. However, it is possible that a negative trend follows the period of improvement. If so, then the outcomes at the Late Responders 42.50-months follow-up is not comparable to the actual 24-months follow-up.

Although this study includes objective data at baseline, there are none at follow-up. Intraoperative data of cartilage lesions are a valuable parameter in this study as it is considered the
gold standard for detecting cartilage lesions in the hip [47, 55]. However, it is not possible to
perform arthroscopy at follow-up to detect potential cartilage lesions, limiting the value of this
baseline data. A more favourable method would have been an MRI using dGEMRIC as it is a
relatively non-invasive method for evaluating the cartilage in the hip. This study is limited by
only using subjective parameters at follow-up, while the HSAS subsections evaluating Hip
activity when young and before symptom onset also suffers from recall bias. The article by
Öhlin et al. did not validate HSAS for retrospective use, but rather for cross-sectional [111].

There is also a risk that this study is under-powered, this is due to us calculating the sample size for detecting a significant mean difference of average size for iHOT-12. The proper way is to calculate the necessary sample sizes for all outcomes and select a sample size that provide sufficient power to all outcomes.

8. Conclusion

There is no outcome difference when comparing the Late responders to the Responders at follow-up. However, the secondary outcomes suggest that the Late responders might differ in in baseline characteristics regarding age, physical activity and chondral status, while being less satisfied with their surgery.

9. Acknowledgements

I would like to thank the Hip study group at the Hospital of Mölndal and the staff at Ortho Center for providing great assistance and introducing me to the exciting field of Sports Medicine.

10. Rescources

- 1. Arthroscopy of the hip; Hawkins; Clin Ortop Rel Res 1989:249:44-7
- 2. The Expanding Role of Hip Arthroscopy in Modern Day Practice; Massa & Kavarthapu; Ind J Orthop 2019;53(1):8-14
- 3. A Swedish hip arthroscopy registry: demographics and development; Sansone et al; Knee Surg Sports Traumatol Arthrosc 2014;22(4):774-80
- 4. Loss to follow-up in cohort studies: how much is too much?; Kristman et al; Eur J Epi 2004;19(8):751-60
- 5. 25-year trends and socio-demographic differences in response rates Finnish adult health behaviour survey; Tolonen et al; Eur J Epi 2006;21(6):409-15
- 6. Clinical Presentation and Disease Characteristics of Femoroacetabular Impingement Are Sex-Dependent; Nepple et al; J Bone Joint Surg 2014;96(20):1683-89
- 7. A non-response analysis of 2-year data in the Swedish Knee Ligament Register; Stålman et al; Knee Surg Sports Traumatol Arthrosc 2017;25(8):2481-87
- 8. The Warwick Agreement on femoroacetabular impingement syndrome (FAI syndrome): an international consensus statement; Griffin et al; Br J Sports Med 2016;50(19);1169-76.
- Relationship between physical activity and hip pain in persons with and without cam or pincer morphology: a population-based case-control study; Kopec et al; Osteoarthritis and Cartilage 2017;25(7);1055-1061
- A cam deformity is gradually acquired during skeletal maturation in adolescent and young male soccer players: a prospective study with minimum 2-year follow-up; Agricola et al; Am J Sports Med 2014;42(4);798-806
- 11. Functional Outcomes and Cam Recurrence After Arthroscopic Treatment of Femoroacetabular Impingement in Adolescents. Degen et al; Arthroscopy 2017;33(7):1361-1369
- 12. The Otto Aufranc Award. On the Aetiology of the Cam Deformity: A Cross-sectional Pediatric MRI Study; Carsen et al; Clin Orthop Relat Res 2014;(472(2):430-436
- 13. Hip morphology influences the pattern of damage to the acetabular cartilage: femoroacetabular impingement as a cause of early osteoarthritis of the hip; Beck et al; J Bone Surg Br 2005;87(7):1012-1018
- 14. Femoroacetabular impingement: a cause for osteoarthritis of the hip; Ganz et al; Clin Orthop Relat Res 2003;417:112–20
- 15. Clinical presentation of patients with symptomatic anterior hip impingement; Clohisy et al; Clin Orthop Relat Res 2009;467(3):638-644
- 16. The FADIR test accuracy for screening cam and pincer morphology in youth ice hockey players; Casartelli et al; J Sci Med Sports 2018;21(2):134-138
- 17. Physical examination tests for the diagnosis of femoroacetabular impingement. A systematic review; Pacheco-Carillo et al; Phys Ther Sport 2016;21:87-93
- 18. Diagnostic accuracy of clinical tests for the diagnosis of hip femoroacetabular impingement/labral tear: a systematic review with meta-analysis; Reiman et al; Br J Sports Med 2015;49(12):811
- 19. The Diagnostic Accuracy of a Clinical Examination in Determining Intra-articular Hip Pain for Potential Hip Arthroscopy Candidates; Martin et al; Arthroscopy 2008;24(9):1013-1018
- Positive FABER distance test is associated with higher alpha angle in symptomatic patients; Knee Surgery, Sports Traumatology, Arthroscopy 2018 doi:10.1007/s00167-018-5031-2
- 21. A Systematic Approach to the Plain Radiographic Evaluation of the Young Adult Hip; Clohisy et al; J Bone Joint Surg Am. 2008; 90(4) 47–66

- 22. A new radiological index for assessing asphericity of the femoral head in cam impingement; Gosvig et al; J Bone Joint Surg Br. 2007;89(10):1309-1316
- 23. Anteroposterior pelvic radiographs to assess acetabular retroversion: high validity of the "cross-oversign"; Jamali et al; J Orthop res 2007;25(6);758-765
- 24. Reliability of radiographic signs for acetabular retroversion; Krappe et al; Int Ortop 2011;35(6);817-21
- 25. Relationship Between the Lateral Center-Edge Angle and 3-Dimensional Acetabular Coverage; Wylie et al; Orthop J Sports Med 2017;5(4):2325967117700589. Published 2017 Apr 12. doi:10.1177/2325967117700589
- 26. Femoroacetabular impingement: current concepts and controversies; Sankar et al; Orthop Clin North Am. 2013;44:575–89
- 27. Herniation pits in the femoral neck: a radiographic indicator of femoroacetabular impingement?; Kim et al; Skeletal Radiol. 2011;40(2):167-72
- 28. Herniation pits as a radiographic indicator of pincer-type femoroacetabular impingement in symptomatic patients; Ji et al; Knee Surg Sports Traumatol Arthrosc 2014;22(4):860-6
- 29. Imaging prevalence of femoroacetabular impingement in symptomatic patients, athletes, and asymptomatic individuals: A systematic review; Mascarenhas et al; Eur J Radiol 2016;85(1):73-95
- 30. What Is the Association Between Sports Participation and the Development of Proximal Femoral Cam Deformity? A Systematic Review and Meta-analysis; Nepple et al; Am J Sports Med 2015;43(11):2833-40.
- 31. Hip arthroscopy versus best conservative care for the treatment of femoroacetabular impingement syndrome (UK FASHIoN): a multicentre randomised controlled trial; Griffith et al; Lancet 2018;391(10136):2225-35.
- 32. Conservative treatment for femoroacetabular impingement syndrome: personalised hip therapy and the FASHION trial; Wall et al: Br J Sports Med. 2016;50(19):1217–23.
- 33. Comparative systematic review of the open dislocation, mini-open, and arthroscopic surgeries for femoroacetabular impingement; Matsuda et al; Arthroscopy 2011;27(2):252-69.
- 34. Outcome after hip arthroscopy for femoroacetabular impingement in 289 patients with minimum 2-year follow-up; Sansone et al; Scand J Med Sci Sports 2017;27(2):230-35.
- 35. Description and mid-term results of the 'over the top' technique for the treatment of the pincer deformity in femoroacetabular impingement; Ilizaliturri et al; J Hip Preserv Surg 2015;2(4):369-73.
- 36. Outcome after hip arthroscopy for femoroacetabular impingement in 289 patients with minimum 2-year follow-up; Sansone et al; Scand J Med Sci Sports 2017;27(2):230-5.
- 37. The Hip Sports Activity Scale (HSAS) for patients with femoroacetabular impingement; Naal et al; Hip Int 2013;23(2):204-11.
- 38. Persistent or recurrent symptoms after arthroscopic surgery for femoroacetabular impingement: A review of imaging findings; Philippon et al; J Med Imaging Radiat Oncol 2019;63(1):15-24.
- 39. Revision Hip Arthroscopy Indications and Outcomes: A Systematic Review; Sardana et al; Arthroscopy 2015;31(10);2047-55.
- 40. Radiologic and intraoperative findings in revision hip arthroscopy; Heyworth et al; Arthroscopy 2007;23(12):1295-302.
- 41. Hip arthroscopy: complications in 1054 cases; Clarke et al; Clin Orthop Relat Res 2003;(406):84-8.
- 42. Complications of hip arthroscopy; Sampson; Clin Sports Med 2001; 20(4):831-5.
- 43. What Are the Risk Factors for Revision Surgery After Hip Arthroscopy for Femoroacetabular Impingement at 7-year Followup?; Pascal et al; Clin Orthop Relat Res 2017;475(4):1169-77.
- 44. Radiographic predictors of femoroacetabular impingement treatment outcomes; Degen et al; Knee Surg Traumatol Arthrosc 2017;25(1):36-44.
- 45. Efficacy of Nonsteroidal Anti-Inflammatory Drug Prophylaxis for Heterotrophic Ossification in Hip Arthroscopy: A Systematic Review; Yeung et al; Arthroscopy 2016;32(3):519-25.
- 46. Physeal widening in the knee due to stress injury in child athletes; Laor et al; AKR Am J Roentgenol 2006;186(5):1260-4.
- 47. Acetabular Labral Tears, Beaule et al; J Bone Joint Surg 2009;91(3):701-10.
- 48. Acetabular labral tears rarely occur in the absence of bony abnormalities; Wenger et al; Clin Orthop Relat Res 2004;(426):145-50.
- 49. Bucket-handle tear of acetabular labrum accompanying posterior dislocation of the hip; Dameron et al; J Bone Joint Surg Am. 1959;41-A(1):131-4.

- 50. The acetabular labral tear: an arthroscopic classification; Lage et al; Arthroscopy 1996;12(3):269-72.
- 51. The prevalence of acetabular labral tears and associated pathology in a young asymptomatic population; Lee et al; Bone Joint J 2015;97-B(5):623-7.
- 52. Review of Acetabular Labral Tears in Dancers; Kern-Scott et al; J Dance Med Sci 2011;15(4):149-56.
- 53. Clinical presentation of patients with tears of the acetabular labrum; Burnett et al; J Bone Joint Surg Am 2006;88(7):1448-57.
- 54. A comprehensive review of hip labral tears; Groh et al; Curr Rev Musculoskelet Med 2009;2(2):105-17.
- 55. Labral Injuries of the Hip: A Review of Diagnosis and Management; Schmerl et al; J Manipulative Physiol Ther 2005;28(8):632.
- 56. Treatment of Femoro-Acetabular Impingement: Preliminary Results of Labral Refixation; Espinosa et al; J Bone Joint Surg 2006;88(5):925-35.
- 57. Surgical management of labral tears during femoroacetabular impingement surgery: a systematic review; Ayeni et al; knee Surg Sports Traumatol Arthrosc 2014;22(4):753-62.
- 58. The outcome of arthroscopic repair of acetabular labral tears using the iHOT-33; Renouf et al; BMC Musculoskelet Disord 2019;20(1):210; doi: 10.1186/s12891-019-2611-3.
- 59. Management of the Acetabular Labrum; Wolff & Grossman; Clin Sports Med 2016;35(3):345-60.
- 60. Arthroscopic Repair of Acetabular Labral Tears Associated with Femoroacetabular Impingement: 7-10 Years of Long-Term Follow-up Results; Lee et al; Clin Orthop Surg 2019;11(1):28-35.
- 61. Multicenter Analysis of Midterm Clinical Outcomes of Arthroscopic Labral Repair in the Hip: Minimum 5-Year Follow-up; Hevesi et al; Am J Sports Med 2018;46(2):280-7.
- 62. Arthroscopic intervention in early hip disease; McCarthy & Lee; Clin orthop Relat Res 2004;(429):157-62
- 63. The Otto E. Aufranc Award: The role of labral lesions to development of early degenerative hip disease; McCarthy et al; Clin Orthop Relat Res 2001;(393):25-37.
- 64. Chondral lesions in the hip: a review of relevant anatomy, imaging and treatment modalities; Dallich et al; J Hip Presev Surg 2019;6(1):3-15.
- 65. Validation of the classification system for acetabular chondral lesions identified at arthroscopy in patients with femoroacetabular impingement; Konan et al; J Bone Joint Surg Br 2011;93(3):332–6.
- 66. The mechanics of focal chondral defects in the hip; Klennert et al; J Biomech 2017;52:31-7.
- 67. Acetabular Chondral Lesions in Hip Arthroscopy: Relationships Between Grade, Topography, and Demographics; Suarez-Ahedo et al; Am J sports Med 2017;45(11):2501-6.
- 68. Is there a distinct pattern to the acetabular labrum and articular cartilage damage in the non-dysplastic hip with instability?; Shibata et al; Knee Surg Sports Traumatol Arthrosc 2017;25(1);84-93.
- 69. The distribution of nociceptive innervation in the painful hip: a histological investigation; Haversath et al; Bone Joint J 2013;95-B(6):770-6.
- 70. The innervation of the human acetabular labrum and hip joint: an anatomic study; Alzaharani et al; BMC Musculoskelet Discord 2014;15;41 doi: 10.1186/1471-2474-15-41.
- 71. History and physical examination of the hip: the basics; Martin & Palmer; Curr Rev Musculoskelet Med 2013;6(3):219-25.
- 72. Evaluation of Labral Pathology and Hip Articular Cartilage in Patients with Femoroacetabular Impingement (FAI): Comparison of Multidetector CT Arthrography and MR Arthrography; Sahin et al; Pol J Radiol 2014;79:374-80.
- 73. The diagnostic test accuracy of magnetic resonance imaging, magnetic resonance arthrography and computer tomography in the detection of chondral lesions of the hip; Smith et al; Eur J Orthop Surg Traumatol 2013;24(3):335-44.
- 74. Diagnostic and prognostic value of delayed Gadolinium Enhanced Magnetic Resonance Imaging of Cartilage (dGEMRIC) in early osteoarthritis of the hip; Osteoarthritis Cartilage 2017;25(9):1468-77.
- 75. Deciding how best to treat cartilage defects; Oliver-Wels et al; Orthopedics 2016;39:343–50.
- 76. Joint-preserving surgical options for management of chondral injuries of the hip; El Bitar et al; JAm Acad Orthop Surg 2014;22:46–56.
- 77. Management of Labral and Chondral Disease in Hip Preservation Surgery; Salata & Vasileff; Sports Med Arthrosc Rev 2015;23(4):200-4.
- 78. Microfracture: surgical technique and rehabilitation to treat chondral defects; Steadman et al; Clin Orthop Relat Res 2001;391(Suppl):S362–9.

- 79. Microfracture to treat full-thickness chondral defects: surgical technique, rehabilitation, and outcomes; Steadman et al; J Knee Surg 2002;15:170–6.
- 80. Arthroscopic treatment of femoral acetabular impingement in patients with preoperative generalized degenerative changes; Horisberger et al; Arthroscopy 2010;26:623–9.
- 81. Arthroscopic Management of Hip Chondral Defects: A Systematic Review of the Literature; Marquez-Lara et al; Arthroscopy 2016;32(7);1435-43.
- 82. Hip arthroscopy: Indications, outcomes and complications; Jamil et al; Int J Surg 2018;54(Pt B):341-4.
- 83. A short version of the International Hip Outcome Tool (iHOT-12) for use in routine clinical practice; Griffin et al; arthroscopy 2012;28(5):611-6.
- 84. EQ-5D-5L User Guide Basic information on how to use the EQ-5D-5L instrument; van Reenen & Janssen; 2015[Online]; Available at: https://euroqol.org/wp-content/uploads/2016/09/EQ-5D-5L UserGuide 2015.pdf [2019-06-26].
- 85. A user's guide to HAGOS; [Online]; Available at www.koos.nu/HAGOSuserguide.pdf [2019-06-26].
- 86. Snapping Hip Syndrome; Musick & Varacallo; 2019[Online]; Available at: https://www.ncbi.nlm.nih.gov/books/NBK448200/ [2019-06-26].
- 87. Coxa saltans caused by extraarticular synovial chondromatosis overlying an isolated osteochondroma of the greater trochanter: A rare aetiology; Gopisankar Balaji et al; J Clin Orthop Trauma 2015;6(2):126-30.
- 88. Clinical examination and ultrasound of self-reported snapping hip syndrome in elite ballet dancers; Winston et al; Am J Sports Med 2007;35:118–26.
- 89. Understanding and Treating the Snapping Hip; Yi-Meng et al; Sports Med Arthrosc 2015;23(4):194-9.
- 90. The surgical treatment of external coxa saltans (the snapping hip) by Z-plasty of the iliotibial band; Provencher et al; Am J Sports Med 2004;32(2):470-6.
- 91. Endoscopic iliotibial band release for external snapping hip syndrome; Ilizaliturri et al; Arthroscopy 2006;22(5):505-10.
- 92. Extraarticular snapping hip: sonographic findings; Pelsser et al; AJR Am J Roentgenol. 2001;176(1):67-73.
- 93. Extra-articular Snapping Hip A Literature Review; Lewis; Sports Health 2010;2(3):186-90.
- 94. Internal coxa saltans (snapping hip) as a result of overtraining: a report of 3 cases in professional athletes with a review of causes and the role of ultrasound in early diagnosis and management; Wahl et al; Am J Sports Med 2004;32(5):1302-9.
- 95. The management of greater trochanteric pain syndrome: a systematic literature review; Reid; J Orthop 2016;13(1):15–28.
- 96. Comparison of arthroscopic versus open surgery on external snapping hip caused by gluteal muscle contracture; Dai et al; Hip Int 2018;28(2);173-7.
- 97. The surgical treatment of external coxa saltans (the snapping hip) by Z-plasty of the iliotibial band; Provencher et al; Am J Sports Med. 2004;32(2):470-6.
- 98. Endoscopic iliotibial band release for external snapping hip syndrome; Ilizaliturri et al; Arthroscopy 2006;22(5);505-10.
- 99. Extra-articular Snapping Hip: A Literature Review; Lewis; Sports Health 2010;2(3):186-90.
- 100. Hip Arthroscopy: extra-articular Procedures; Perets et al; Hip Int 2019;29(4):346-54.
- 101. Arthroscopic Iliopsoas Fractional Lengthening for Internal Snapping of the Hip: Clinical Outcomes With a Minimum 2-Year Follow-up; El Bitar et al; Am j Sports Med 2014;42(7):1696-703.
- 102. Clinical outcomes and return to sport in competitive athletes undergoing arthroscopic iliopsoas fractional lengthening compared with a matched control group without iliopsoas fractional lengthening; Perets et al; Arthroscopy 2018;34(2):456-63.
- 103. Internal snapping hip syndrome: treatment by endoscopic release of the iliopsoas tendon; Ilizaliturri et al; 2005;21(11):1375-80.
- 104. Central compartment release versus lesser trochanter release of the iliopsoas tendon for the treatment of internal snapping hip: a comparative study; Ilizaliturri et al; Arthroscopy 2014;30(7):790-5.
- 105. Predictors of hip arthroscopy outcomes for labral tears at minimum 2-year follow-up: the influence of age and arthritis; McCormick et al; Arthroscopy 2012;28(10):1359–136
- 106. Outcomes after the arthroscopic treatment of femoroacetabular impingement in a mixed group of high-level athletes; Nho et al; Am J Sports Med. 2011;39 Suppl:14S-19S.

- 107. The Danish National Health Survey 2010. Study design and respondent characteristics. Christensen et al; Scand J Public Health 2012;40(4):391–397
- 108. Response rate to mailed epidemiologic questionnaires: a population-based randomized trial of variations in design and mailing routines; Eaker S. et al; Am J Epidemiol 1998;147(1):74–82
- 109. 25-Year trends and socio-demographic differences in response rates: Finnish adult health behaviour survey; Tolonen H. et al; Eur J Epidemiol 2006;21(6):409–15
- 110. What Is the Association Between Articular Cartilage Damage and Subsequent THA 20 Years After Hip Arthroscopy for Labral Tears?; Dwyer et al; Clin Orthop Relat Res 2019;477(5):1211-20.
- 111. The Hip Sports Activity Scale for patients with femoroacetabular impingement syndrome—Validation in Swedish; Öhlin et al; Wiley 2019; doi.org/10.1002/tsm2.76
- 112. Sex Differences in Self-Reported Hip Function Up to 2 Years After Arthroscopic Surgery for Femoroacetabular Impingement; Joseph et al; Am J Sports Med 2016; 44(1):55-9
- 113. Symptomatic herniation pits of the femoral neck: anatomic and clinical study; Daenen et al; Am J Roentgenol 1997;168(1):149-53
- 114. Femoral neck fracture after arthroscopic management of femoroacetabular impingement: a case report; Ayeni et al; J Bone Joint Surg Am 2011; 93(9);e47; DOI: 10.2106/JBJS.J.00792
- 115. Determinants of Patient Satisfaction and Willingness to Return With Emergency Care; Sun et al; Ann Emerg Med 2000;35(5):426-34.

11. Appendices

11.1 Patient Reported Outcome Measures

11.1.1 Hip Sports Activity Scale

Höft sport aktivitets skala (HSAS)

Uppskatta din aktivitetsnivå vid olika tidpunkter enligt skalan nedan. Fyll i den siffra som stämmer bäst.

Uppskatta din nuvarande aktivitetsnivå (oavsett om du är opererad eller inte)(0-8)

Uppskatta din aktivitetsnivå som den var innan du fick symtom från höften(0-8)

Uppskatta din aktivitetsnivå som den var i yngre tonåren (10-15 års ålder).....(0-8)

8 Tävlingsidrott (Nationell och internationell elitnivå)

Fotboll, ishockey, innebandy, kampsport, tennis, friidrott, inomhusbollsporter, beach-vollyboll

7 Tävlingsidrott (Nationell och internationell elitnivå)

Utförsåkning, snowboard, konståkning, hastighetsåkning med skridskor, danssporter

Tävlingsidrott (Lägre divisioner)

Fotboll, ishockey, innebandy, kampsport, tennis, friidrott, inomhusbollssporter, beach-vollyboll

6 Tävlingsidrott (Nationell och internationell elitnivå)

Golf, tävlingscykling, mountainbike, simning, tävlingsrodd, långdistanslöpning/biathlon, ridning

Tävlingsidrott (Lägre nivå)

Utförsåkning, snowboard, konståkning, hastighetsåkning med skridskor, danssporter

5 Tävlingsidrott (Lägre nivå)

Golf, cykling, mountainbike, simning, tävlingsrodd, långdistanslöpning/biathlon

Motionsidrott

Ishockey, innebandy, kampsport, fotboll, friidrott, beach-volleyboll

4 Motionsidrott

	Tennis, utförsåkning, snowboard, inomhusbollsporter
3	Motionsidrott Aerobics, joggning, styrketräning av nedre extremiteterna, ridning
2	Motionsidrott Tävlingscykling, mountainbike, långdistanslöpning, långfärdsskridskor, golf Dans, inlines åkning
1	Motionsidrott Simning, cykling, promenader, stavgång
0	Inget deltagande i motions- eller tävlingsidrott

volleyboll, promenader

Asterix, inomhusbollsporter: exempelvis squash, badminton, basketboll,

11.1.2 Satisfied with operation

Sku	ılle du göra om operationen om du var i samma situation igen?
0	Ja
0	Nej
0	Ej opererad

11.1.3 The international Hip Outcome Tool 12

FORMULÄR OM LIVSKVALITÉ HOS UNGA AKTIVA MÄNNISKOR MED HÖFTPROBLEM

INSTRUKTIONER

• Dessa frågor handlar om de besvär som du kan uppleva i din höft, hur dessa besvär påverkar ditt liv

	och de känslor du känner som följd av dessa besvär.	
•	Vänligen ange svårighetsgraden av dina höftbesvär genom att markera lin nedanför varje fråga	jen med ett streck
	» Om du markerar längst ut till vänster betyder det att du känner dig påt. Till exempel:	agligt begränsad.
	PÅTAGLIGT /	INGA PROBLEM ALLS
	» Om du markerar l\u00e4ngst ut till h\u00f6ger betyder det att du inte har n\u00e4gra pi Till exempel:	roblem alls med din höft.
	PÅTAGLIGT BEGRÄNSAD	INGA PROBLEM ALLS
	» Om markeringen placeras mitt på linjen betyder det att du är måttligt besvärad, eller med andra ord, mitt emellan 'påtagligt begränsad' och 'inga problem alls'. Det är viktigt att du markerar ända ut i kanten av linjen om det är ytterligheten som bäst beskriver din situation.	TIPS Om du inte utför en aktivitet, föreställ dig hur det skulle kännas i din höft om du var tvungen att utföra aktiviteten.
	Vänligen låt dina svar beskriva den typiska situationen senaste månaden.	
F1	Totalt sett, hur mycket smärta har du i din höft/ljumske?	
	EXTREM SMÄRTA	INGEN SMÄRTA ALLS
F2	Hur svårt är det för dig att ta dig ner på och upp från golvet/mar	ken?
	EXTREMT SVÅRT	INTE SVÅRT ALLS
F3	Hur svårt är det för dig att gå långa distanser?	
	EXTREMT	INTE SVÅRT ALLS

International Hip Outcome Tool 12 (iHOT12) – svensk version 1.0. 2011
Översatt och kulturanpassat till svenska av Roland Thomeé, Pall Sigurgeir Jonasson, Mikael Sansone och Jon Karlsson.
Avdelningen för ortopedi, Sahlgrenska akademin, Göteborgs universitet.
e-mail: roland.thomee@orthop.gu.se

	PÅTAGLIGA BESVÄR	INGA BESVÄR ALLS
F5	Hur mycket besvär har du av att knuffa, dra,	lyfta eller bära tunga föremål?
	PÅTAGLIGA BESVÄR	INGA BESVÄR ALLS
F6	Hur oroad är du över riktningsförändringar n	är du idrottar eller motionerar?
	EXTREMT	INTE OROAD ALLS
F7	Hur mycket smärta har du i din höft <i>efter</i> akt	ivitet?
	EXTREM SMÄRTA	INGEN SMÄRTA ALLS
F8	Hur oroad är du ö∨er att lyfta upp och bära b	parn på grund av din höft?
	EXTREMTOROAD	INTE OROAD ALLS
F9	Hur mycket besvär har du med sexuella akti	viteter på grund av din höft?
	☐ Detta är inte relevant för mig	
	PÅTAGLIGA BESVÄR	INGA BESVÄR ALLS
F10	Hur mycket tid är du medveten om dina besv	vär med din höft?
	KONSTANT MEDVETEN	INTE MEDVETEN ALLS
F11	Hur oroad är du över din möjlighet att upprät	tthålla din önskade fysiska nivå?
	EXTREMT OROAD	INTE OROAD ALLS
F12	Hur distraherande/störande är dina höftproblem?	?
	EXTREMT	INTE ALLS
DIS	STRAHERANDE/ STÖRANDE	DISTRAHERANDE
	SINGANIE	STÖRANDE

International Hip Outcome Tool 12 (IHOT12) – svensk version 1.0. 2011
Översatt och kulturanpassat till svenska av Roland Thomeé, Pall Sigurgeir Jonasson, Mikael Sansone och Jon Karlsson,
Avdelningen för ortopedi, Sahligrenska akadenini, Göteborgs universitet.

e-mail: roland.thomee@orthop.gu.se

11.1.4 Copenhagen Hip and Groin Outcome Scale

HAGOS Frågeformulär om höft- och/eller ljumskproblem							
_ CPR nr:							
rågorna genom att kryssa för det alternativ som pa vss för varje fråga. Du skall svara på alla frågorna. e upplevt besväret under den senaste veckan, så a som du känner dig mest nöjd med.	Om en fråga inte gälle						
vss för varje fråga. Du skall svara på alla frågorna. de upplevt besväret under den senaste veckan, så a som du känner dig mest nöjd med. om och besvär du har haft i din höft och/eller ljumsi	Om en fråga inte gäll ange det alternativ so						
vss för varje fråga. Du skall svara på alla frågorna. e upplevt besväret under den senaste veckan, så a som du känner dig mest nöjd med.	Om en fråga inte gäll ange det alternativ so						
vss för varje fråga. Du skall svara på alla frågorna. de upplevt besväret under den senaste veckan, så a som du känner dig mest nöjd med. om och besvär du har haft i din höft och/eller ljumstrar på följande frågor. e/obehag i höften och/eller ljumsken? Sällan Ibland Ofta	Om en fråga inte gäll ange det alternativ so ke under den senast						
vss för varje fråga. Du skall svara på alla frågorna. de upplevt besväret under den senaste veckan, så a som du känner dig mest nöjd med. om och besvär du har haft i din höft och/eller ljumstrar på följande frågor. e/obehag i höften och/eller ljumsken? Sällan Ibland Ofta ckande eller andra ljud från höften och/eller ljumsken? Sällan Ibland Ofta m med att få benen långt ut åt sidan?	Om en fråga inte gälli ange det alternativ so ke under den senast Alltid						
vss för varje fråga. Du skall svara på alla frågorna. Se upplevt besväret under den senaste veckan, så a som du känner dig mest nöjd med. om och besvär du har haft i din höft och/eller ljumstrar på följande frågor. e/obehag i höften och/eller ljumsken? Sällan Ibland Ofta ckande eller andra ljud från höften och/eller ljumsken? Sällan Ofta h med att få benen långt ut åt sidan? Lite Måttliga Stora m med att ta steget fullt ut när du går?	Om en fråga inte gällinge det alternativ som ke under den senast Alltid Hela tiden Mycket stora						

The Copenhagen Hip and Groin Outcome Score (HAGOS). Svensk version 1.0.

Stelhet

Följande frågor handlar om **stelhet i höften och/eller ljumsken**. Stelhet medför besvär att komma igång eller ett ökat motstånd när du böjer höften och/eller ljumsken. **Ange i hur stor grad du har upplevt stelhet i höften och/eller ljumsken under den senaste veckan**.

S6	Hur stel är du i Inte alls □	din höft och/eller Lite □	ljumske när du ju Måttligt □	st har vaknat på Mycket □	morgonen? Extremt	
S7	vilat dig?		•		tt du har suttit eller	legat och
	Inte alls	Lite □	Måttligt □	Mycket	Extremt	
Sm	ärtor					
P1	Hur ofta har du Aldrig □	ont i höften och/ Varje månad □	eller ljumsken? Varje vecka □	Varje dag □	Alltid	
P2	med dina höft- Aldrig	ont på andra stäl och/eller ljumskp Varje månad		/eller ljumsken s Varje dag	om du tycker häng Alltid	er ihop
sen		Ange graden			/eller ljumsken ui närta du har u	
P3	Sträcka ut höfte Ingen	n helt och hållet Lätt □	Måttlig □	Svår	Mycket svår □	
P4 I	Böja höften helt od Ingen □	ch hållet Lätt □	Måttlig □	Svår	Mycket svår □	
P5	Gå upp- eller ne Ingen □	edför trappor Lätt □	Måttlig □	Svår	Mycket svår □	
P6	Om natten när d Ingen □	lu ligger ned (sm Lätt □	ärtor som förstör o Måttlig □	lin sömn) Svår □	Mycket svår □	
P7	Sitta eller ligga Ingen □	Lätt □	Måttlig □	Svår	Mycket svår □	

The Copenhagen Hip and Groin Outcome Score (HAGOS). Svensk version 1.0.							
sena		Ange grader			h/eller ljumsken und märta du har up		
P8	Stående Ingen	Lätt	Måttlig □	Svår	Mycket svår □		
P9	Gå på hårt unde Ingen □	erlag, på asfalt e Lätt	ller sten Måttlig □	Svår	Mycket svår □		
P10	Gå på ojämnt u Ingen □	nderlag Lätt □	Måttlig □	Svår □	Mycket svår □		
Fysi	sk funktion, d	agliga aktivite	eter				
följa			siska funktion. Ang s enaste veckan , p		besvär du har haf din höft och/eller	ti	
A1	Gå uppför trapp Inga □	oor Lätta	Måttliga	Stora	Mycket stora		
A2	Böja dig ner, te Inga □	x för att plocka Lätta □	upp något från golve Måttliga □	Stora	Mycket stora		
A3	Kliva i/ur bil Inga	Lätta □	Måttliga □	Stora	Mycket stora		
A4	Ligga i sängen Inga □	(vända dig eller Lätta □	hålla höften i samm Måttliga □	a läge under lå Stora □	ng tid) Mycket stora □		

The Copenhagen Hip and Groin Outcome Score (HAGOS). Svensk version 1.0.

Funktion, sport och fritid

Följande frågor handlar om din fysiska förmåga. Du skall svara på ALLA frågor. Om en fråga inte gäller dig eller om du inte upplevt besväret under den senaste veckan, så ange det alternativ som passar bäst in och som du känner dig mest nöjd med. Ange vilken grad av besvär du har haft i följande aktiviteter under den senaste veckan, på grund av problem med din höft och/eller ljumske.

SPI	Inga	Lätta	Måttliga □	Stora	Mycket stora	
SP2	Springa Inga □	Lätta □	Måttliga □	Stora	Mycket stora	
SP3	Vrida/snurra kro Inga □	pppen när du stå Lätta □	r på benet Måttliga	Stora	Mycket stora	
SP4	Gå på ojämnt ur Inga □	iderlag Lätta □	Måttliga □	Stora	Mycket stora	
SP5	Springa så snabl Inga	ot du kan Lätta □	Måttliga □	Stora	Mycket stora	
SP6	Föra benet fram liknande	åt kraftigt och/e	ller till sidan, exemp	pelvis som vid	en spark, skridskoste	g eller
	Inga	Lätta	Måttliga □	Stora	Mycket stora	
SP7	uppbromsningar	, riktningsförän	dringar eller liknand	de	empelvis acceleration	ier,
	Inga	Lätta □	Måttliga □	Stora	Mycket stora	
SP8	Situationer där b som möjligt)	enet rör sig hel	t ut i ytterläge (med	ytterläge mena	ıs så långt ut från kro	ppen
	Inga	Lätta □	Måttliga □	Stora	Mycket stora	

The Copenhagen Hip and Groin Outcome Score (HAGOS). Svensk version 1.0.

Delta i fysisk aktivitet

Följande frågor handlar om din förmåga att delta i fysiska aktiviteter. Med fysiska aktiviteter menas idrottsaktiviteter, men även andra aktiviteter, där man blir lätt andfådd. Ange i vilken grad din förmåga att delta i önskade fysiska aktiviteter har varit påverkade under senaste veckan, på grund av dina problem med din höft och/eller ljumske.

PA1	1 Kan du delta i önskade fysiska aktiviteter så länge du vill?							
	Alltid	Ofta	Ibland	Sällan	Aldrig			
		_			П			
PA2				normala prestations	nivå?			
	Alltid	Ofta	Ibland	Sällan □	Aldrig			
	ш	ы		Ц	П			
Live	kvalitet							
LIVS	Kvaiitet							
Q1	Hur ofta blir du p	oåmind om dina	problem med hö	ften och/eller ljumsl	ken?			
	Aldrig	Varje månad	Varje vecka	Varje dag	Alltid			
	Ц	ы			Ц			
Q2	Har du ändrat dit	t sätt att leva för	att undgå att på	fresta höften och/ell	er ljumsken?			
	Inget alls	Något	Måttligt	I stor utsträckning	Totalt			
		ь						
Q3	Hur stora probler	n har du generel		ch/eller ljumske?				
	Inga	Lätta	Måttliga	Stora	Mycket stora			
		Ц		Ц	Ш			
Q4	Påverkar dina pro	blem med höfte	n och/eller ljum	sken ditt humör i en	negativ riktning?			
	Aldrig	Sällan	Ibland	Ofta	Alltid			
	Ш	П	П	Ц	П			
Q5	Känner du dig be	gränsad p.g.a. pr	roblem med din	höft och/eller ljums	ke?			
	Aldrig	Sällan	Ibland	Ofta	Alltid			
	П			П	П			

Tack för att du har besvarat Alla frågorna!

11.1.5 Hip-VAS

Höftenkät

Hur skulle du skatta din höftfunktion på en skala 0 - 100? 0 = extremt dålig funktion och 100 = perfekt funktion.

11.1.6 EQ5D-5L

Kryssa under varje rubrik bara i EN ruta som bäst beskriver din hälsa IDAG. **RÖRLIGHET** Jag har inga svårigheter med att gå omkring Jag har lite svårigheter med att gå omkring Jag har måttliga svårigheter med att gå omkring Jag har stora svårigheter med att gå omkring Jag kan inte gå omkring PERSONLIG VÅRD Jag har inga svårigheter med att tvätta mig eller klä mig Jag har lite svårigheter med att tvätta mig eller klä mig Jag har måttliga svårigheter med att tvätta mig eller klä mig Jag har stora svårigheter med att tvätta mig eller klä mig Jag kan inte tvätta mig eller klä mig VANLIGA AKTIVITETER (t ex arbete, studier, hushållssysslor, familje- eller fritidsaktiviteter) Jag har inga svårigheter med att utföra mina vanliga aktiviteter Jag har lite svårigheter med att utföra mina vanliga aktiviteter Jag har måttliga svårigheter med att utföra mina vanliga aktiviteter Jag har stora svårigheter med att utföra mina vanliga aktiviteter Jag kan inte utföra mina vanliga aktiviteter SMÄRTOR/BESVÄR Jag har varken smärtor eller besvär Jag har lätta smärtor eller besvär Jag har måttliga smärtor eller besvär Jag har svåra smärtor eller besvär Jag har extrema smärtor eller besvär ORO/NEDSTÄMDHET Jag är varken orolig eller nedstämd Jag är lite orolig eller nedstämd Jag är ganska orolig eller nedstämd Jag är mycket orolig eller nedstämd Jag är extremt orolig eller nedstämd

Sweden (Swedish) v.2 \circledcirc 2010 EuroQol Group. EQ-5DTM is a trade mark of the EuroQol Group

• Vi vill veta hur bra eller dålig din hälsa är IDAG.

- Den här skalan är numrerad från 0 till 100.
- 100 är den <u>bästa</u> hälsa du kan tänka dig. 0 är den <u>sämsta</u> hälsa du kan tänka dig.
- Sätt ett X på skalan för att visa hur din hälsa är IDAG.
- Skriv nu i rutan nedan det nummer du har markerat på skalan.

DIN HÄLSA IDAG =

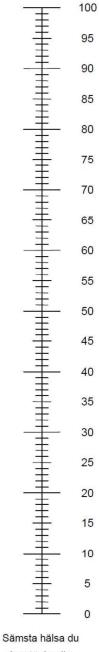

Bästa hälsa du kan tänka dig

kan tänka dig

Sweden (Swedish) v.2 \odot 2010 EuroQol Group. EQ-5DTM is a trade mark of the EuroQol Group

11.2 Sample Correspondence

Hej!

Vi är mycket tacksamma om du kan ta dig tid och fylla i enkäten då den är ett viktigt redskap i vårt fortlöpande forsknings- och kvalitetsarbete på kliniken.

Hör gärna av dig om du har några frågor!

Här kommer länken igen.

http://lulab.orthop.gu.se/hoftenkat/startsida.php?grupp=harald&tidpunkt=24 man

Tack på förhand!

Med vänlig hälsning

11.3 Surgeon reported data

Höftregisterparametrar

						Dagens datum
Personnummer						
Namn	9	31 32	<u> </u>	<u> </u>	Н	ö Vä
Ev idroff						
Symtomduration:	ar		mån			
Re-operation:						
Ja Nej						
Diagnos:						
☐ CAM		☐ Teres			Intern snapp	ping hip
☐ Pincer		☐ Fri krop		8	Extern snap	
Mixed		Labrum:	skada	9	Cystor aceta	
Chondromatos		Artros		s	Cystor capı	nt/collum
☐ Psoastendinos		Annan o	rsak		76 - 5	
Broskskada:		☐ Ingen	broskskad	a		
Lokal:						
☐ ACETABULUM						
Orsak: Impingement	Trauma	□ОА) j	Iatrogen	Annat
	on: Softening or wave sign	2 Clea			amination	4 Exposed bone
□a	□ b □ c			□ a □	lb □c	□ a □ b □ c
a = < 1/3 av avståndet mell	an labrum och f	ossan.	b = 1	> 1/3 av a	vståndet mella	n labrum och fossan

a = < 1/3 av avstandet mellan labrum och fossan. c = > 2/3 av avståndet mellan labrum och fossan.

Lokal:					
☐ CAPUT					
Orsak: Impingement	Trauma	□ OA □ C	OCD	☐ Iatrogen	Annat
ICRS: 0 Normal	☐ 1 Nearly normal	normal	Sverely abnormal >50% djup	ned till l	ely abnormal, ben
Åtgärder:					
Resektion:	☐ CAM	☐ Pincer		Mediala osteof	yter
Labrum:	Sutur	☐ Debridering		Resektion	
Psoas:	☐ Debridering	☐ Tenotomi			
Teres:	Resektion	☐ Debridering			
Excision:	☐ Fri kropp	☐ Lat plica			
☐ Mikrofrakturering					
Synovektomi					
Trochanterbursektomi	i				
Annat			*******		assaurana.
Op-datum		Längd		Vikt	************
Op-tid:		2			
Sträcktid:		•			
Dagkir: Ja	□ Nej				
Avvikelse: Mycl	ket blödning	☐ Leden gick ej	att se	Annat	
Komplikationer: besk	riv				***************************************
***************************************		******************		***********	***********
Operatör:					
Assistent:					
Övrigt					